







Gumboro disease severe swollen



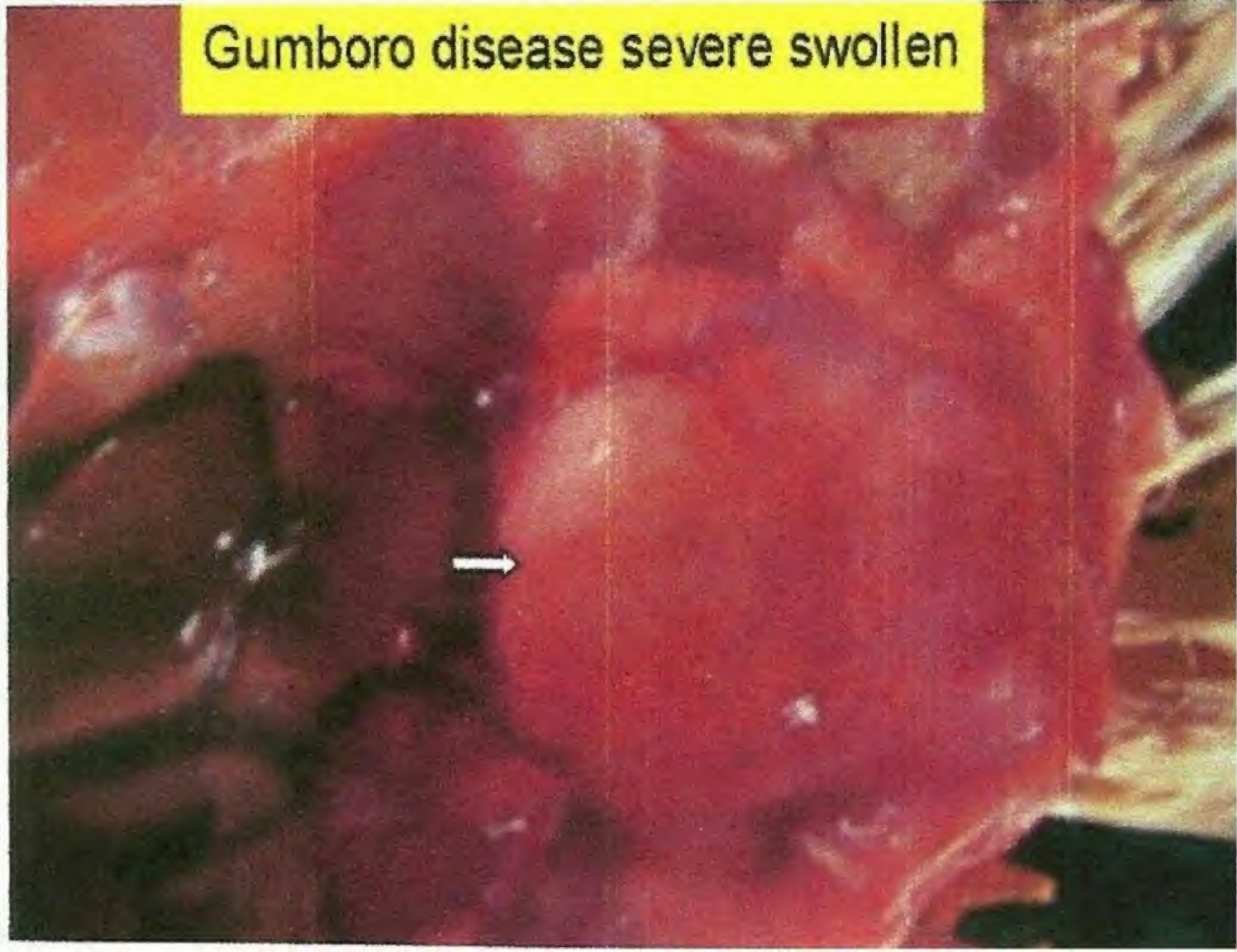

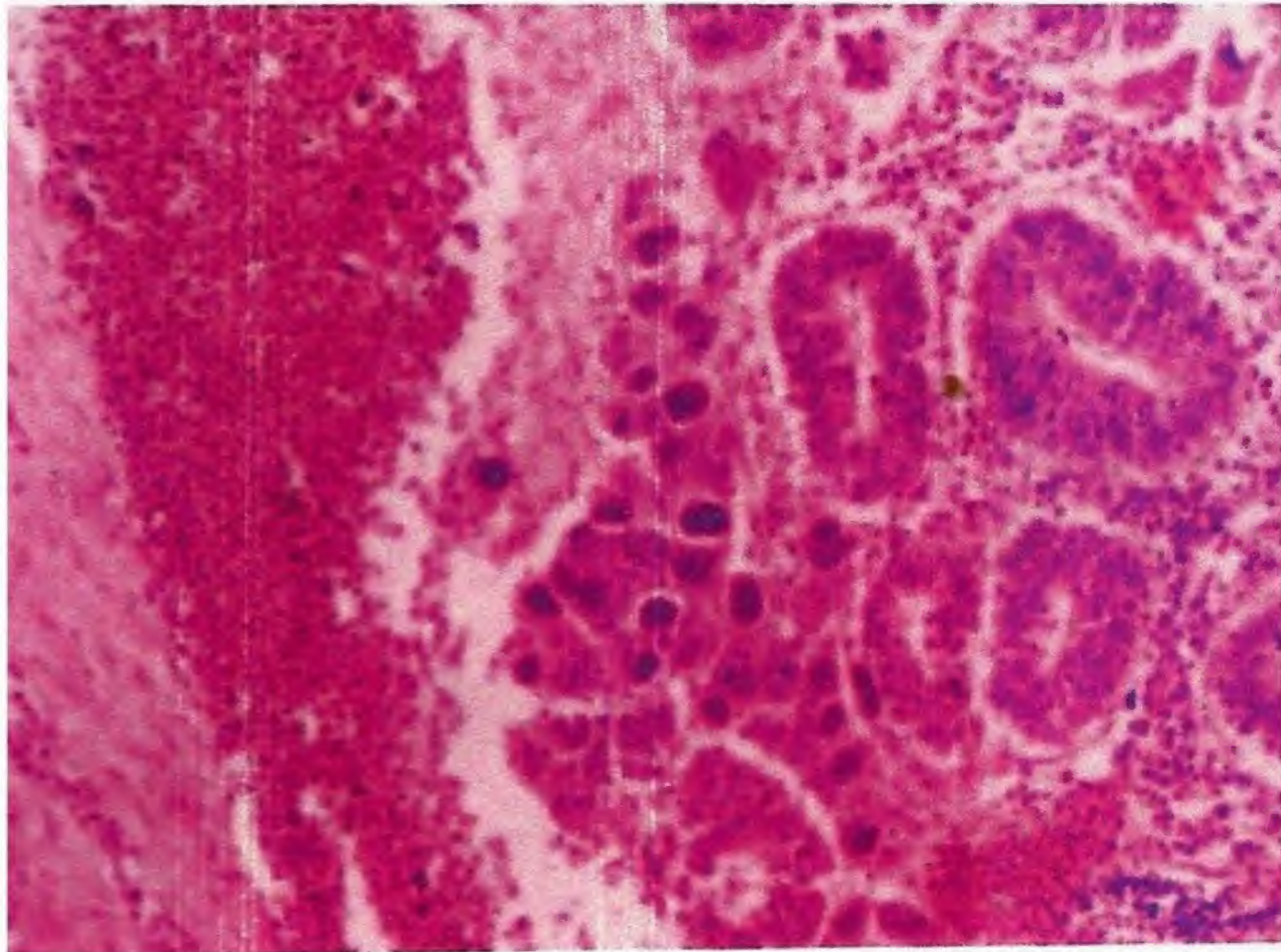

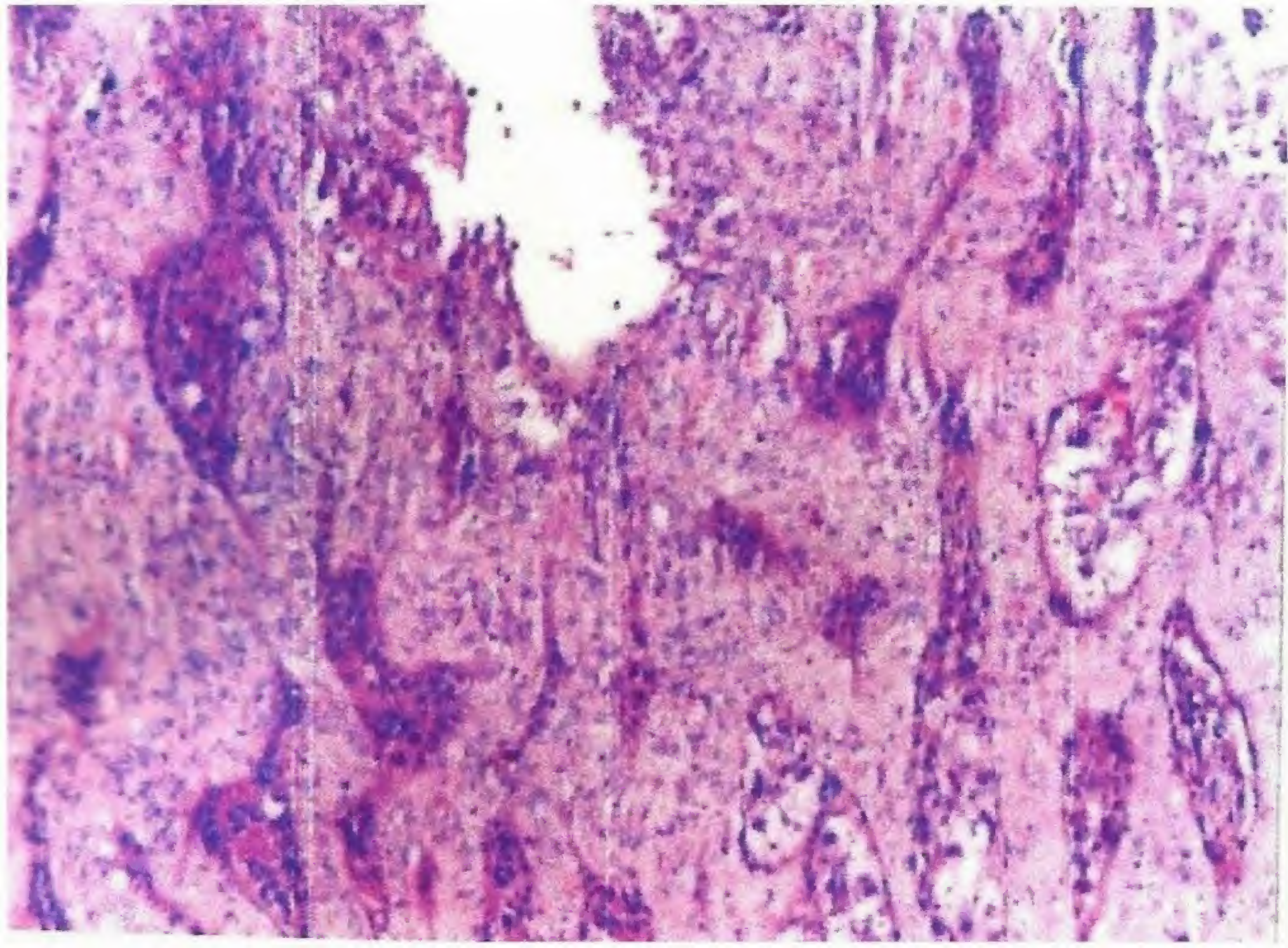

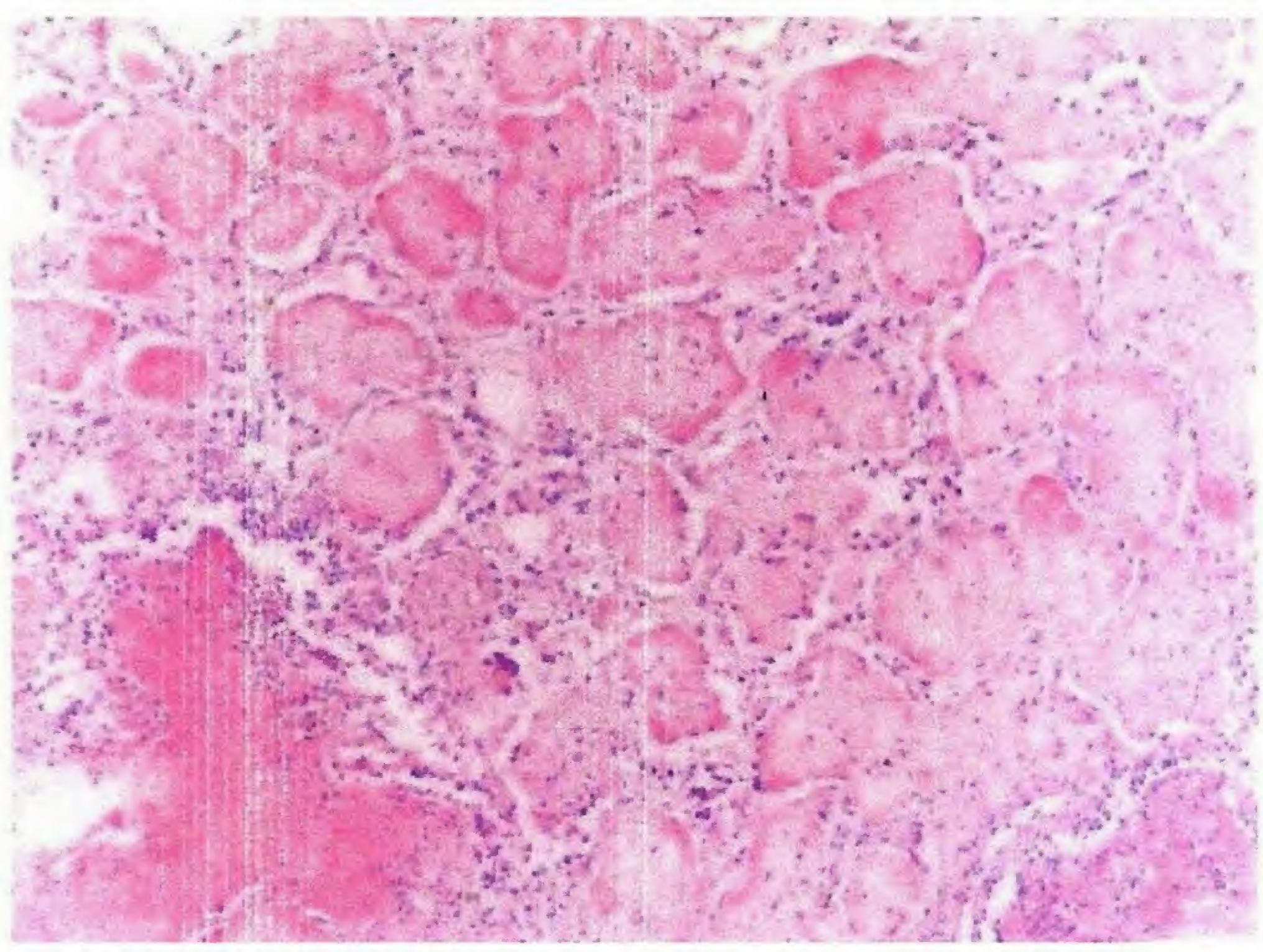

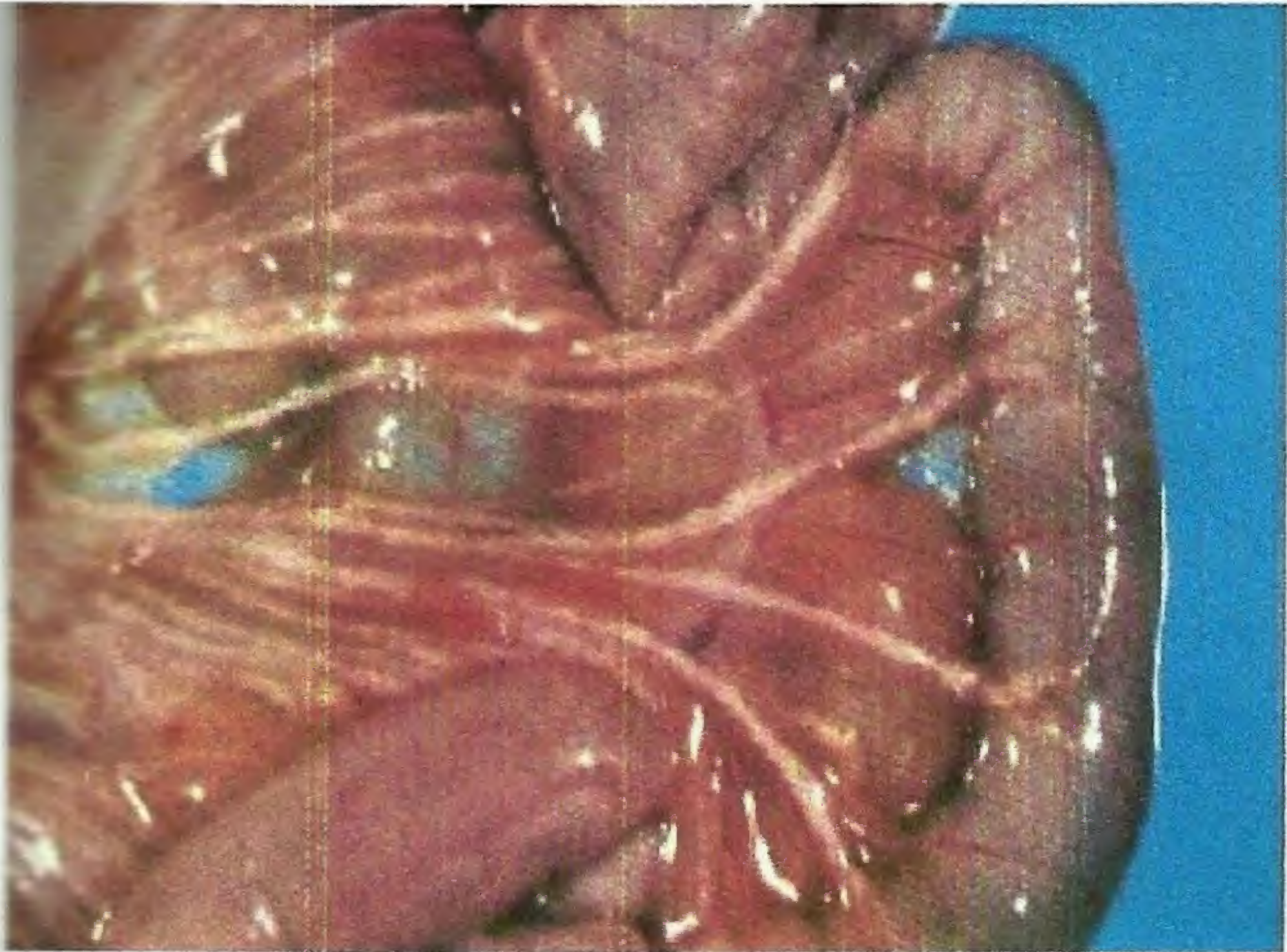

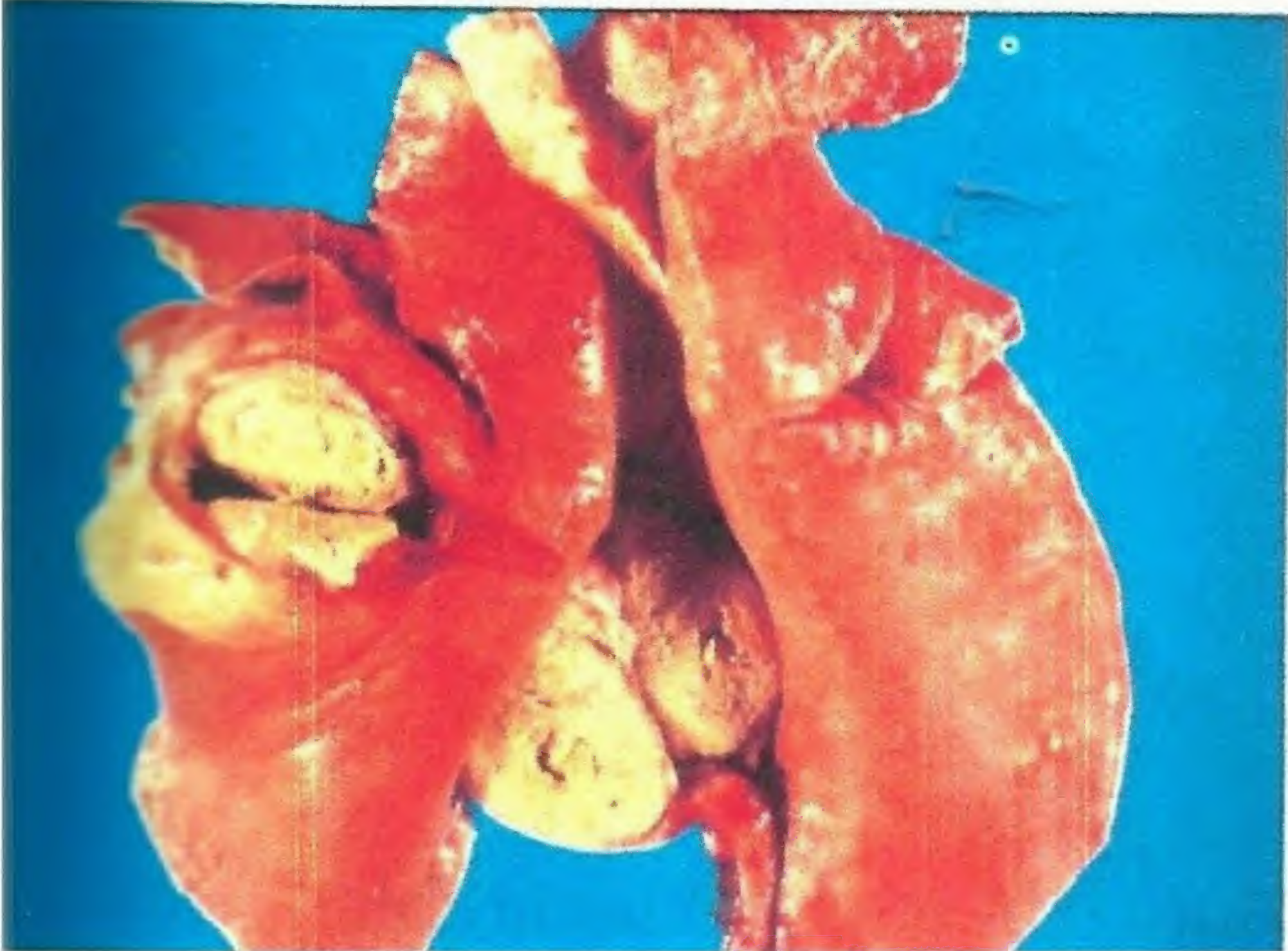

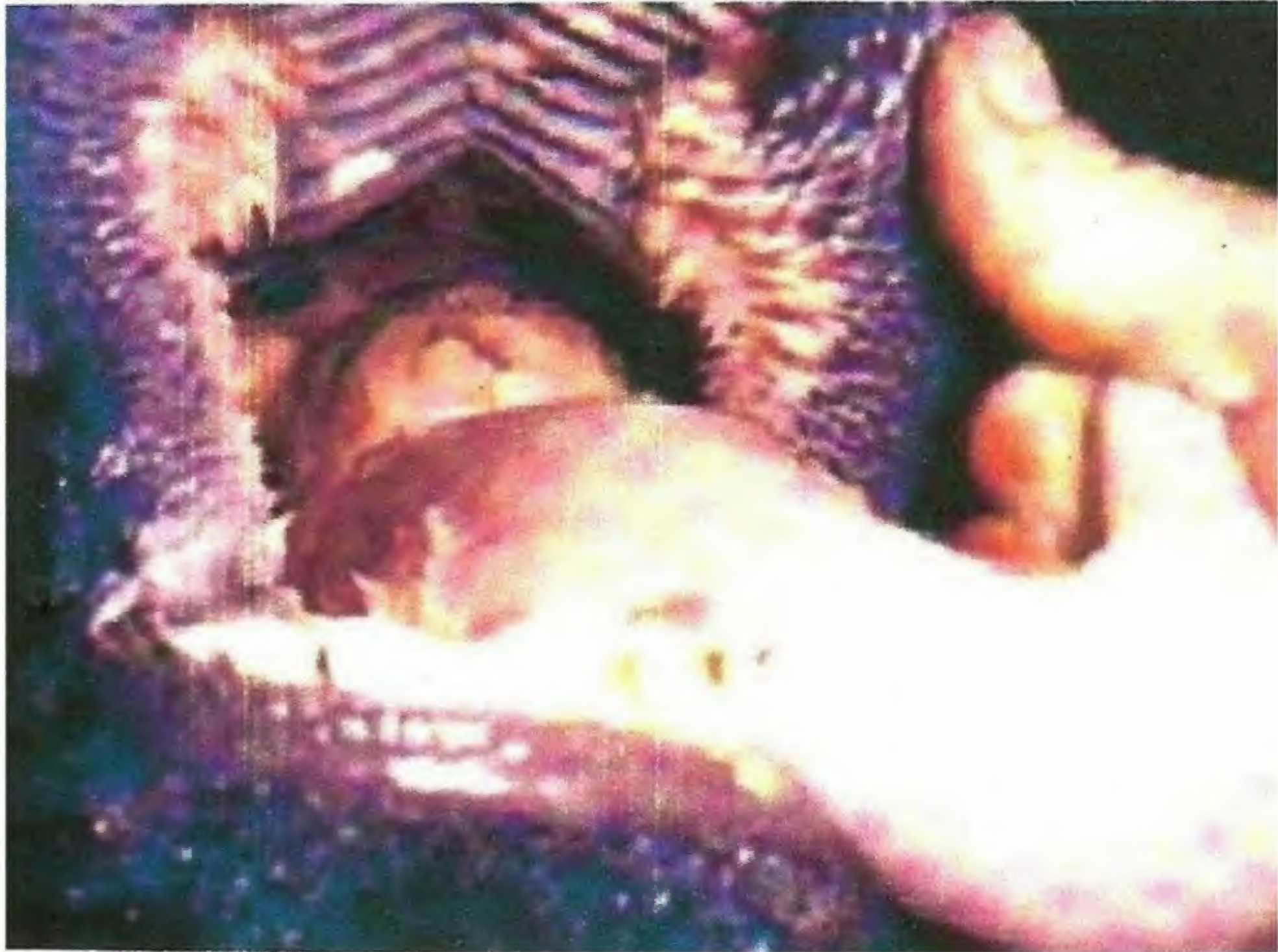

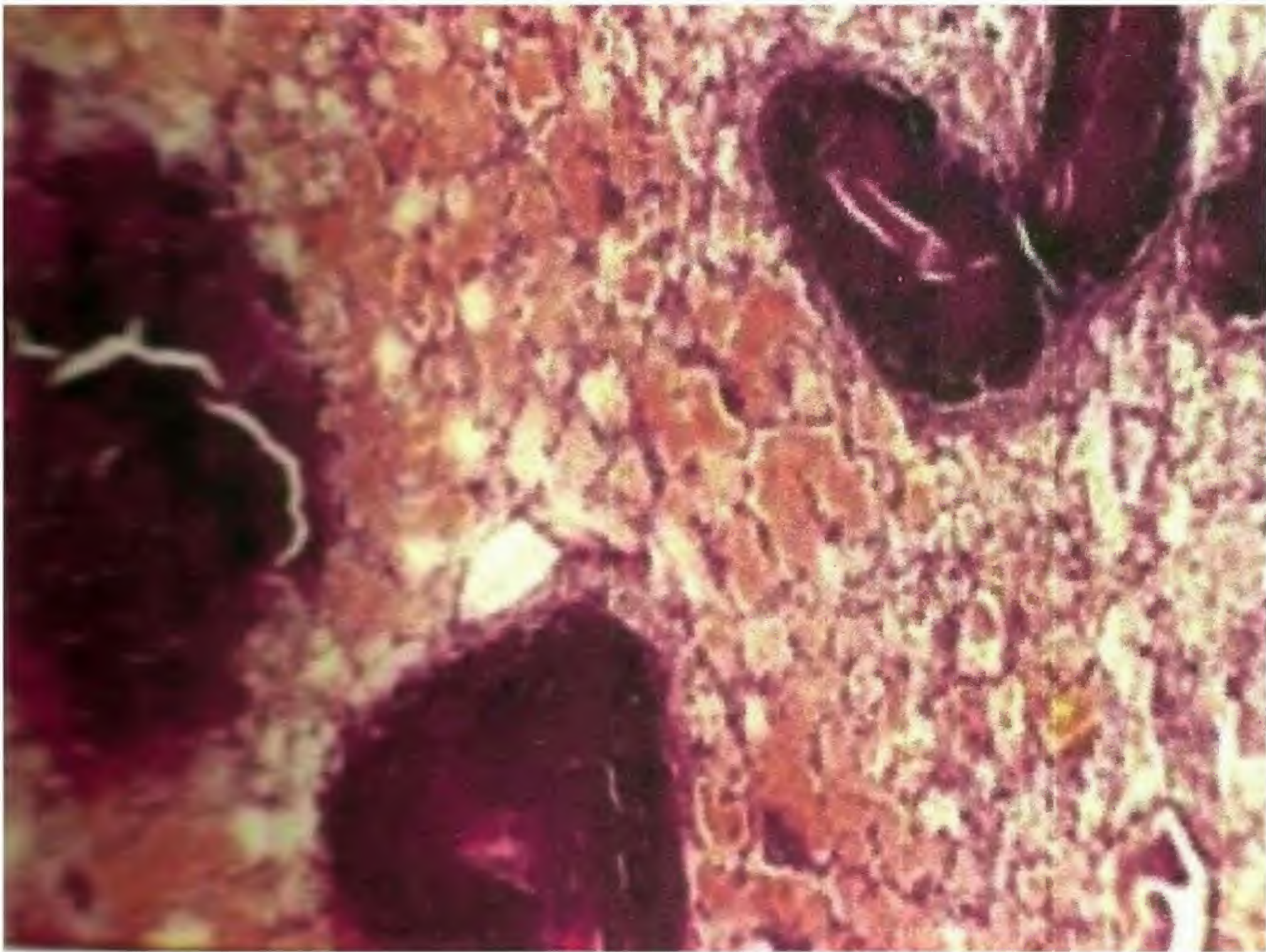

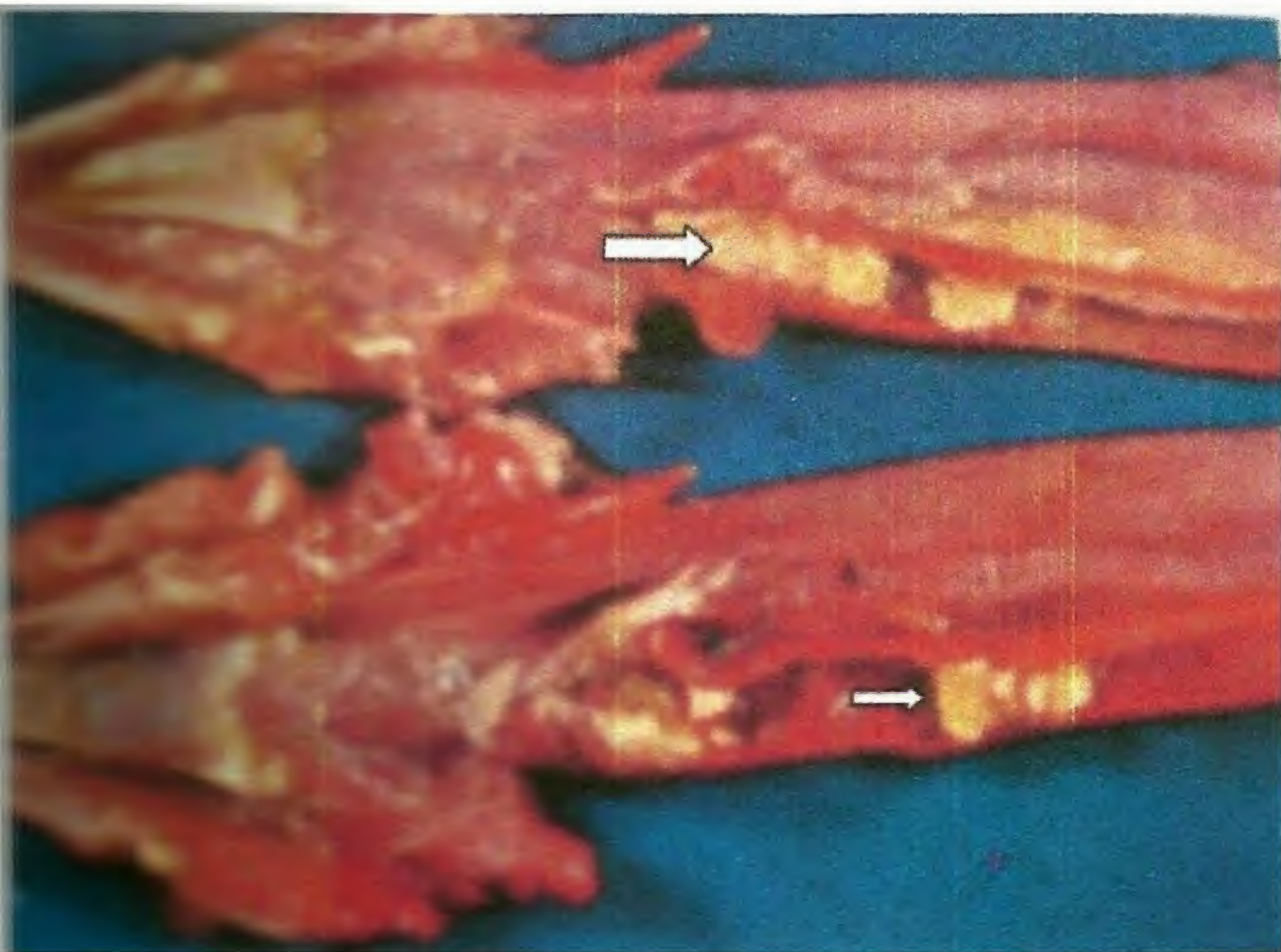

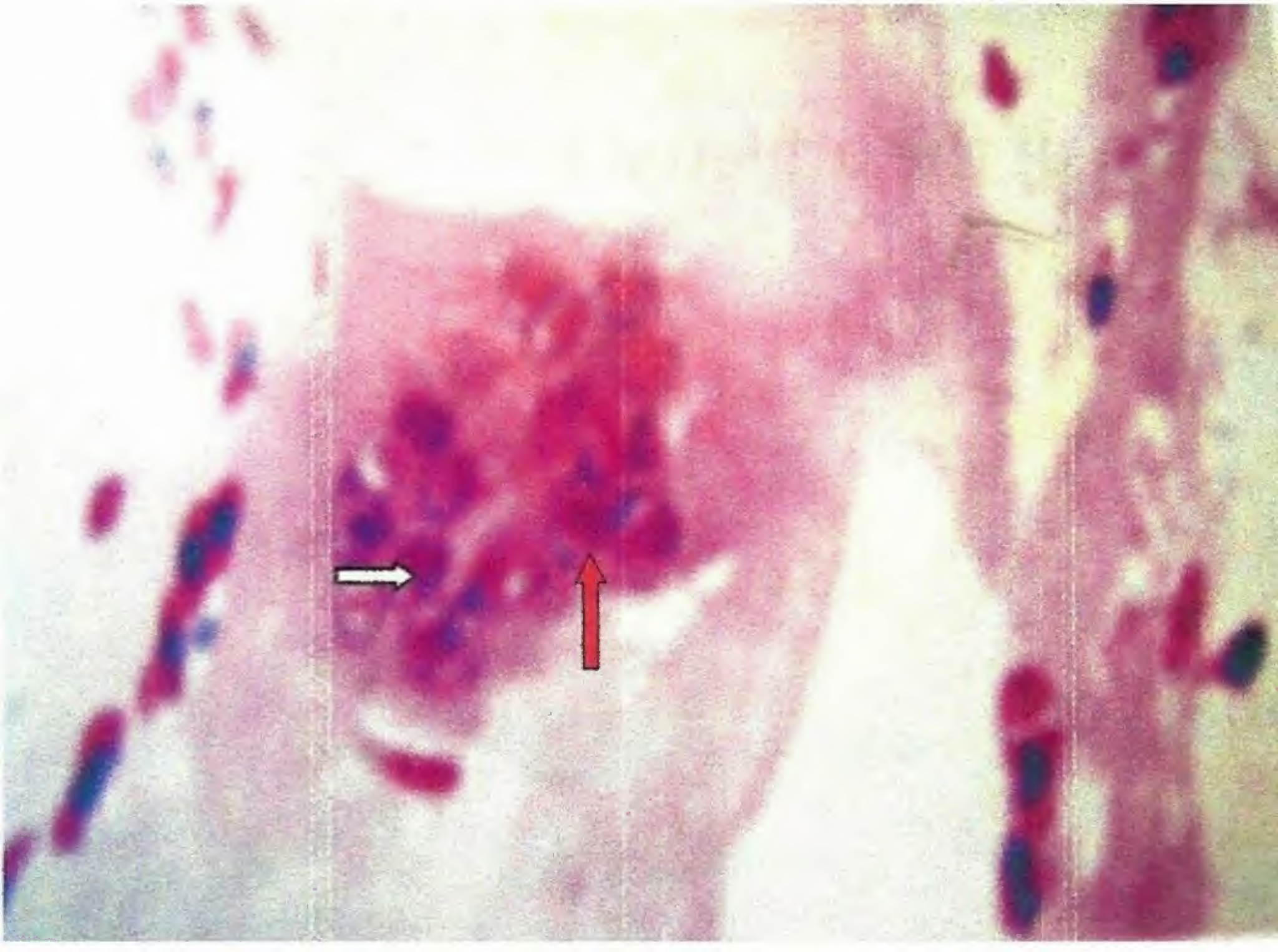

# Gumboro disease hemorrhagic bursa



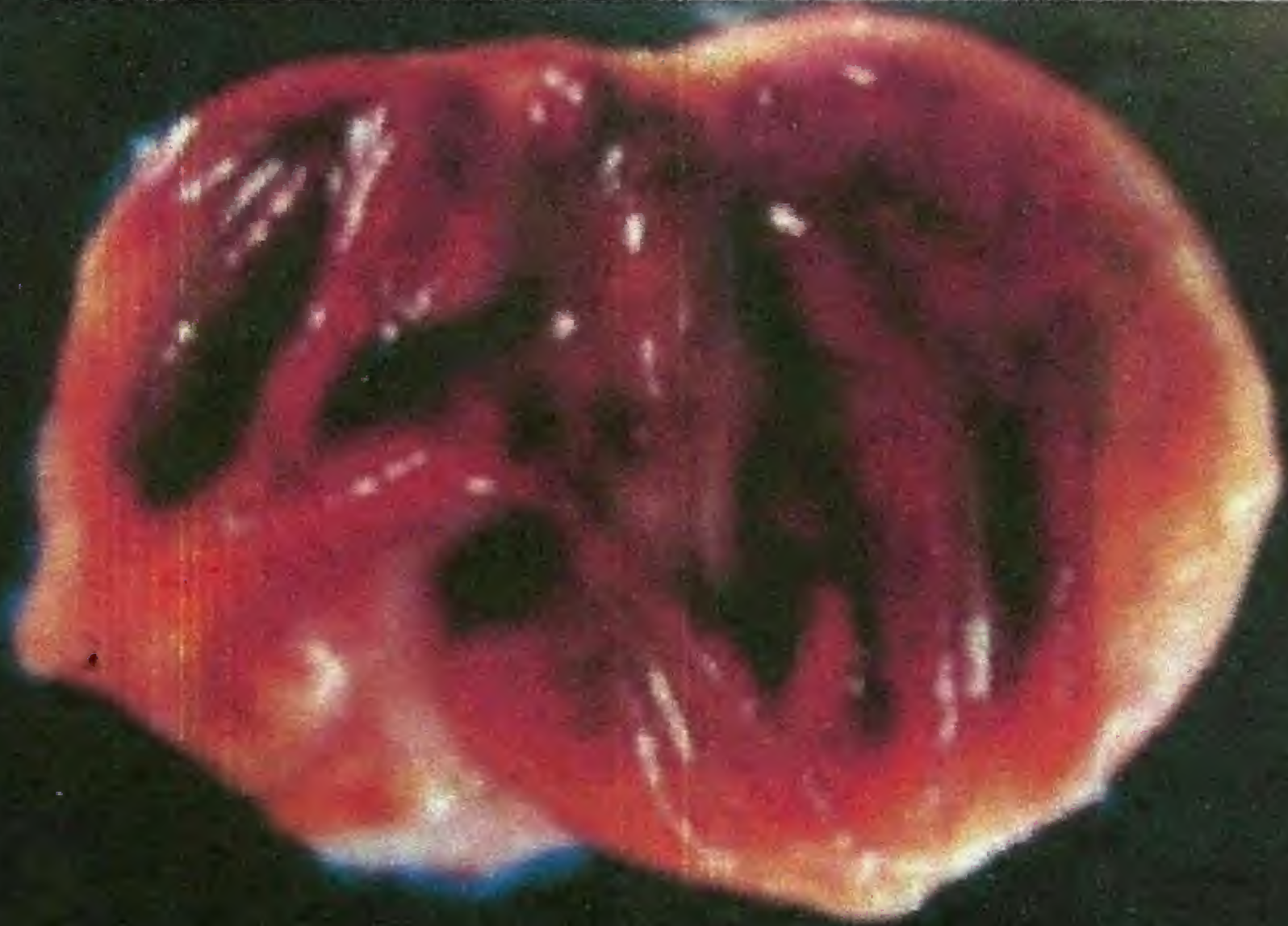

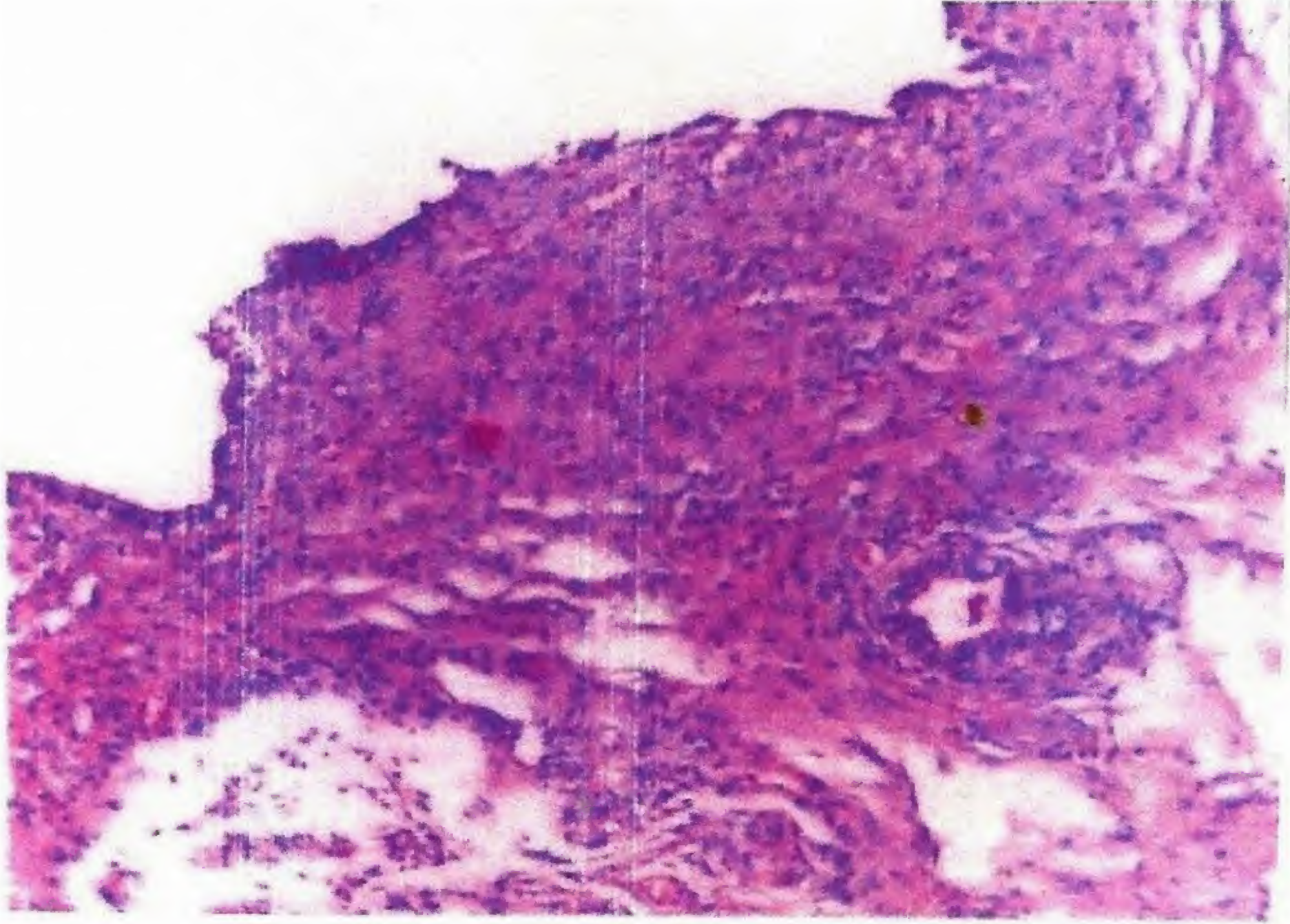

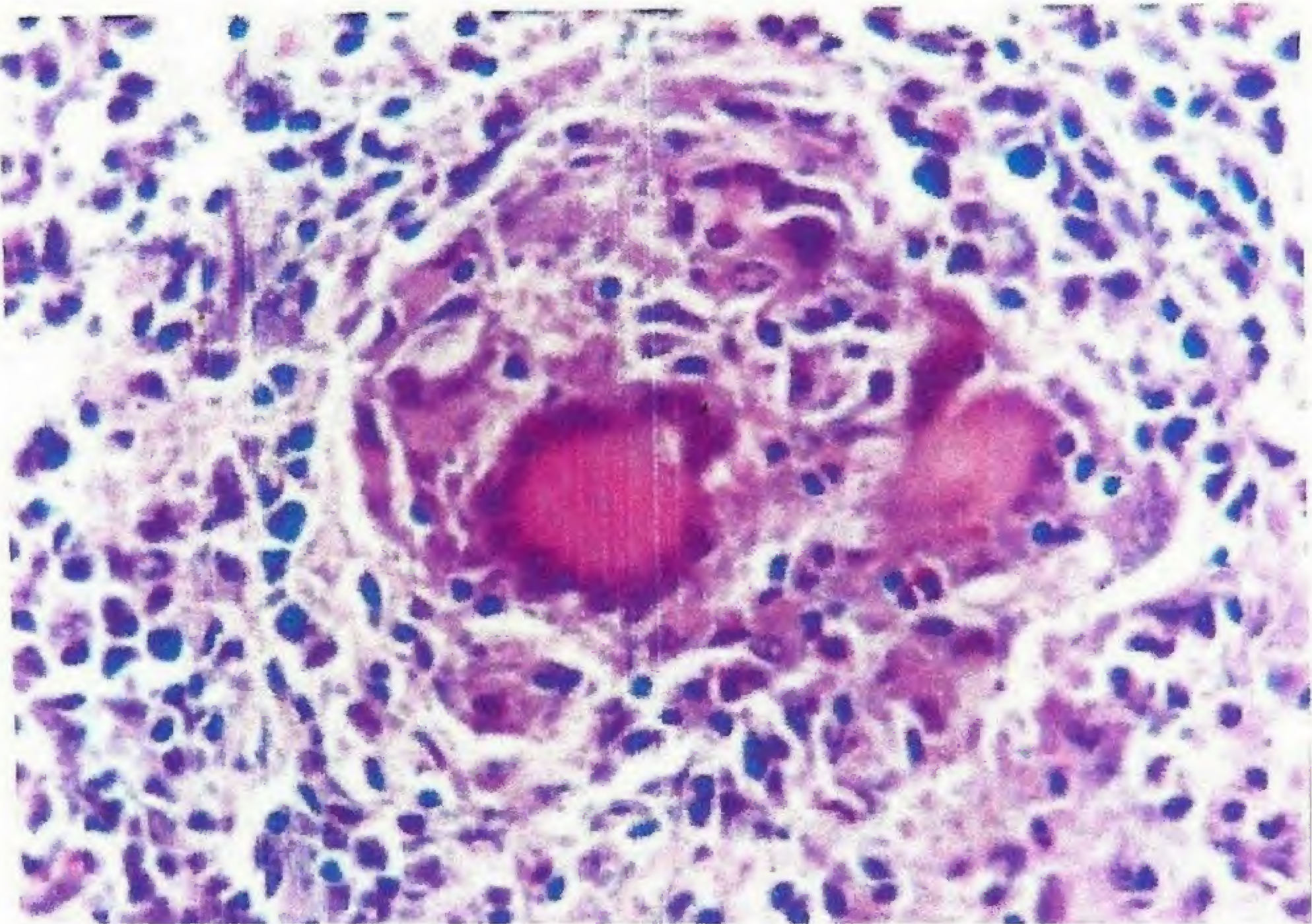

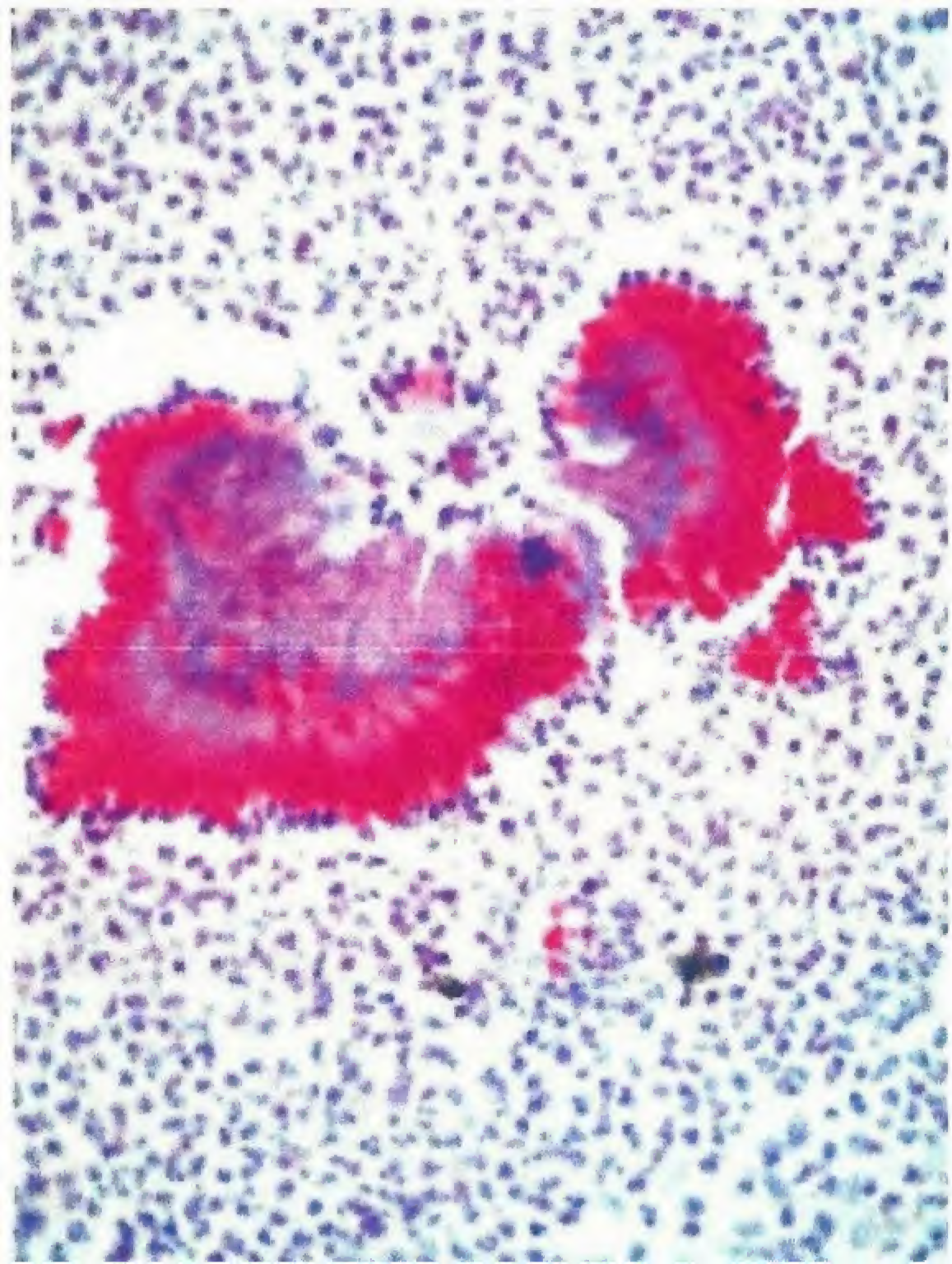

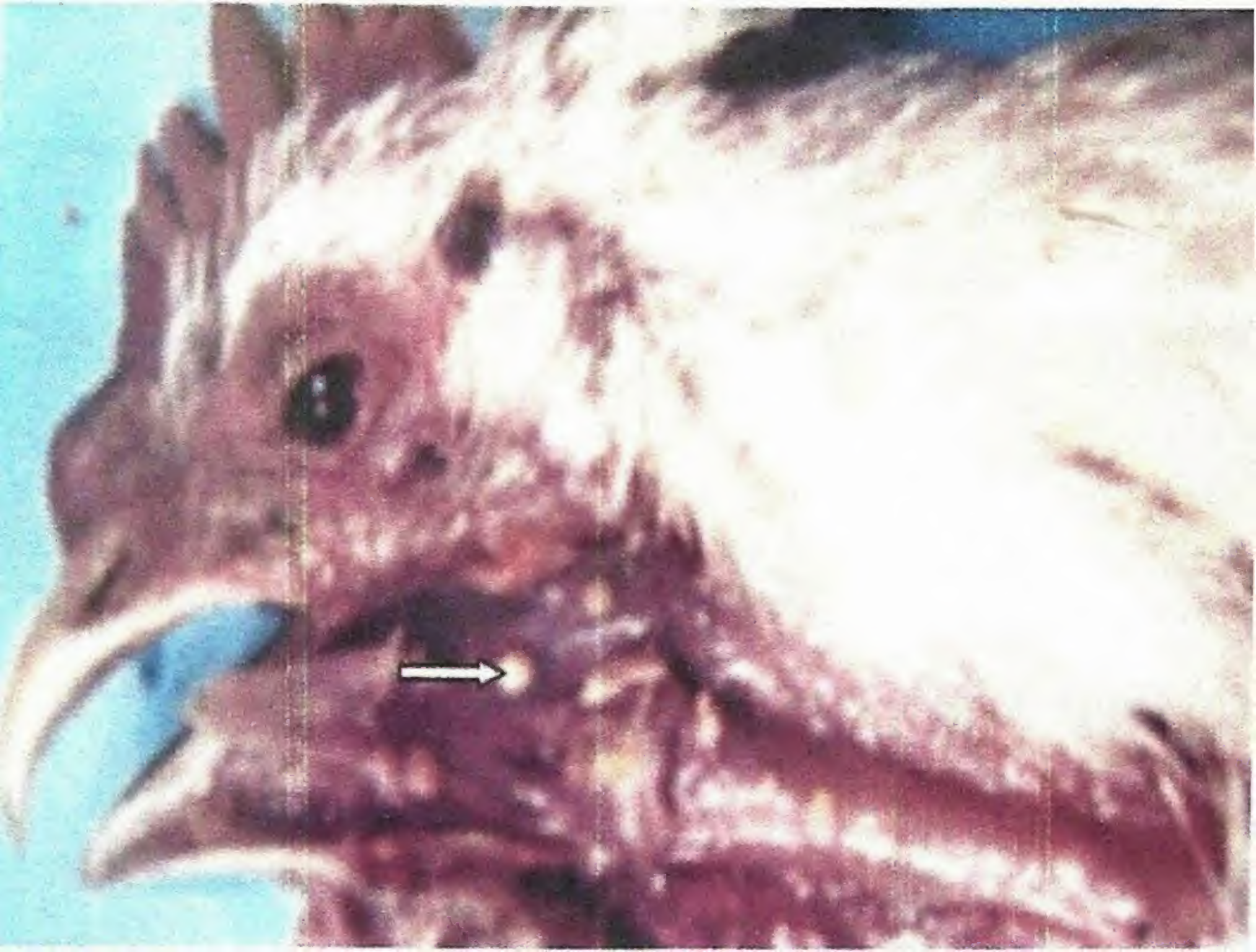

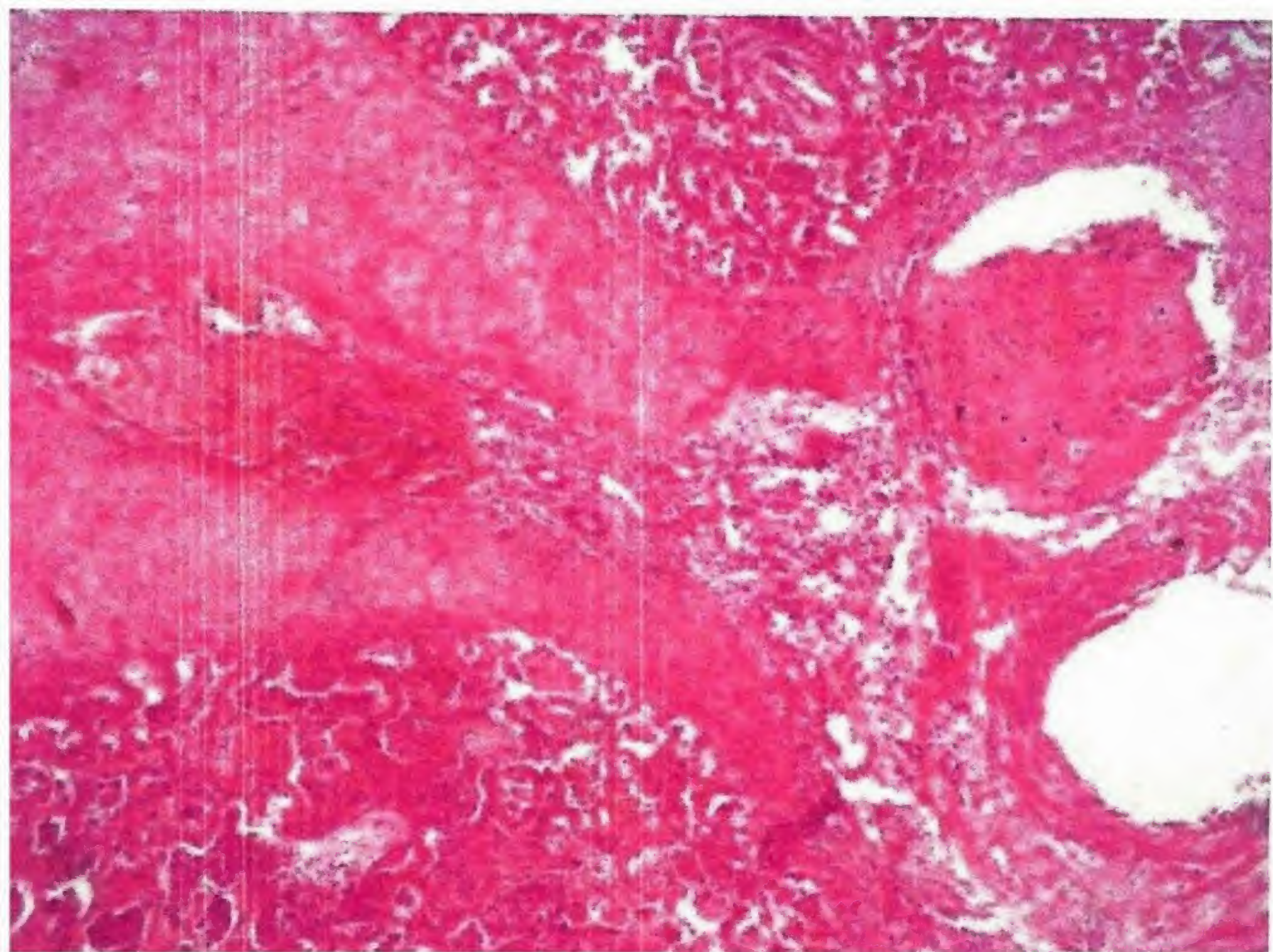

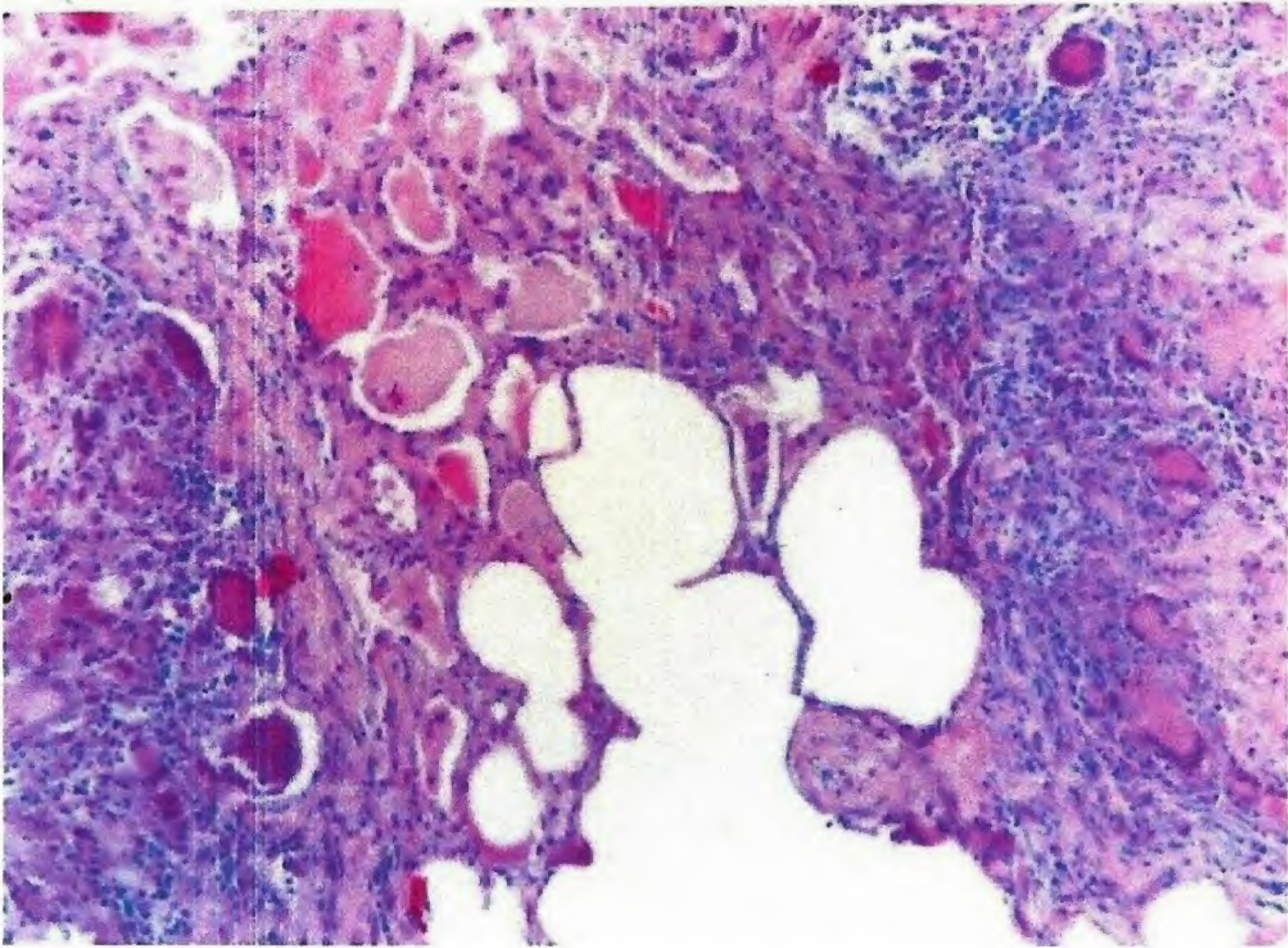

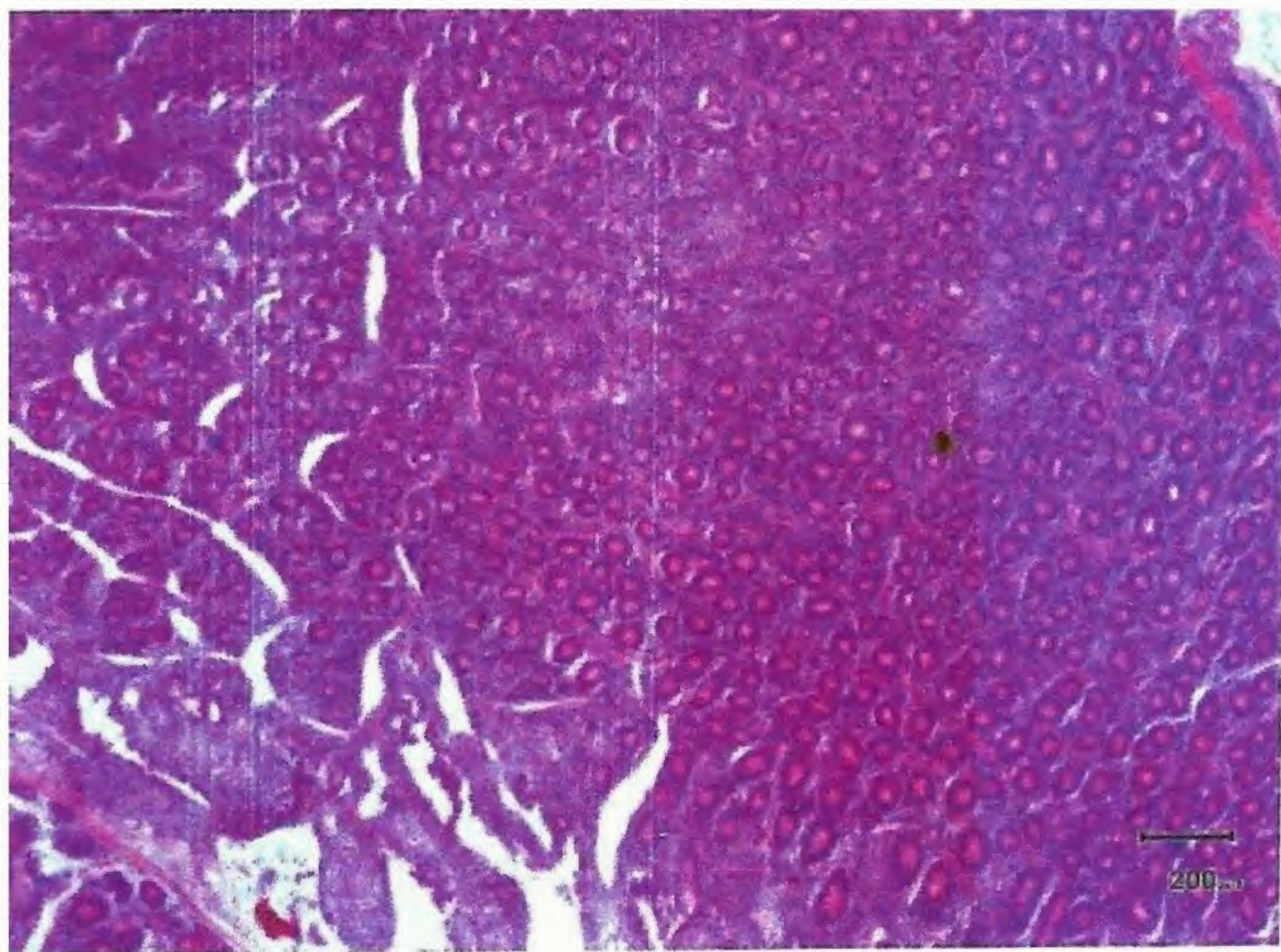

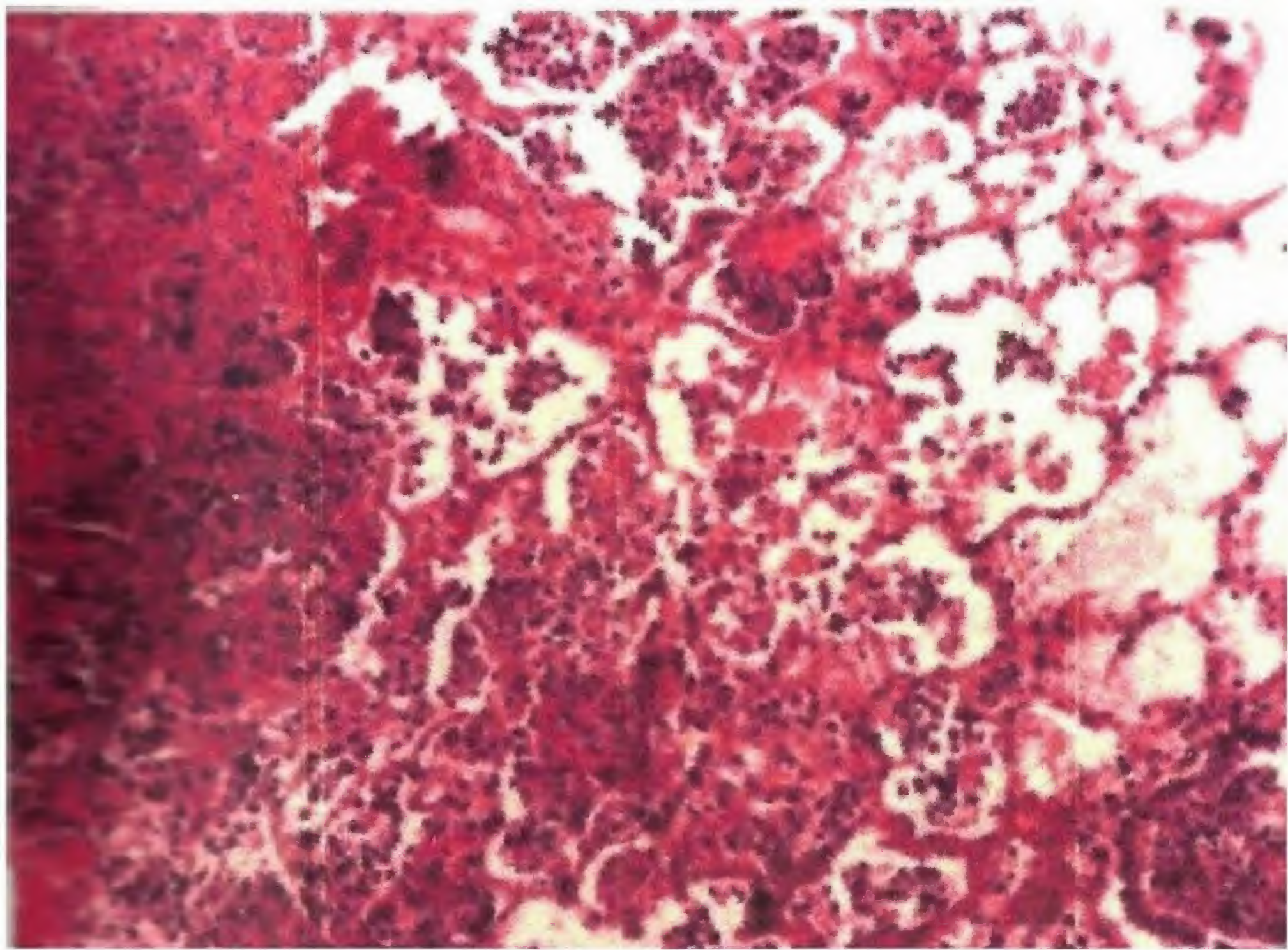

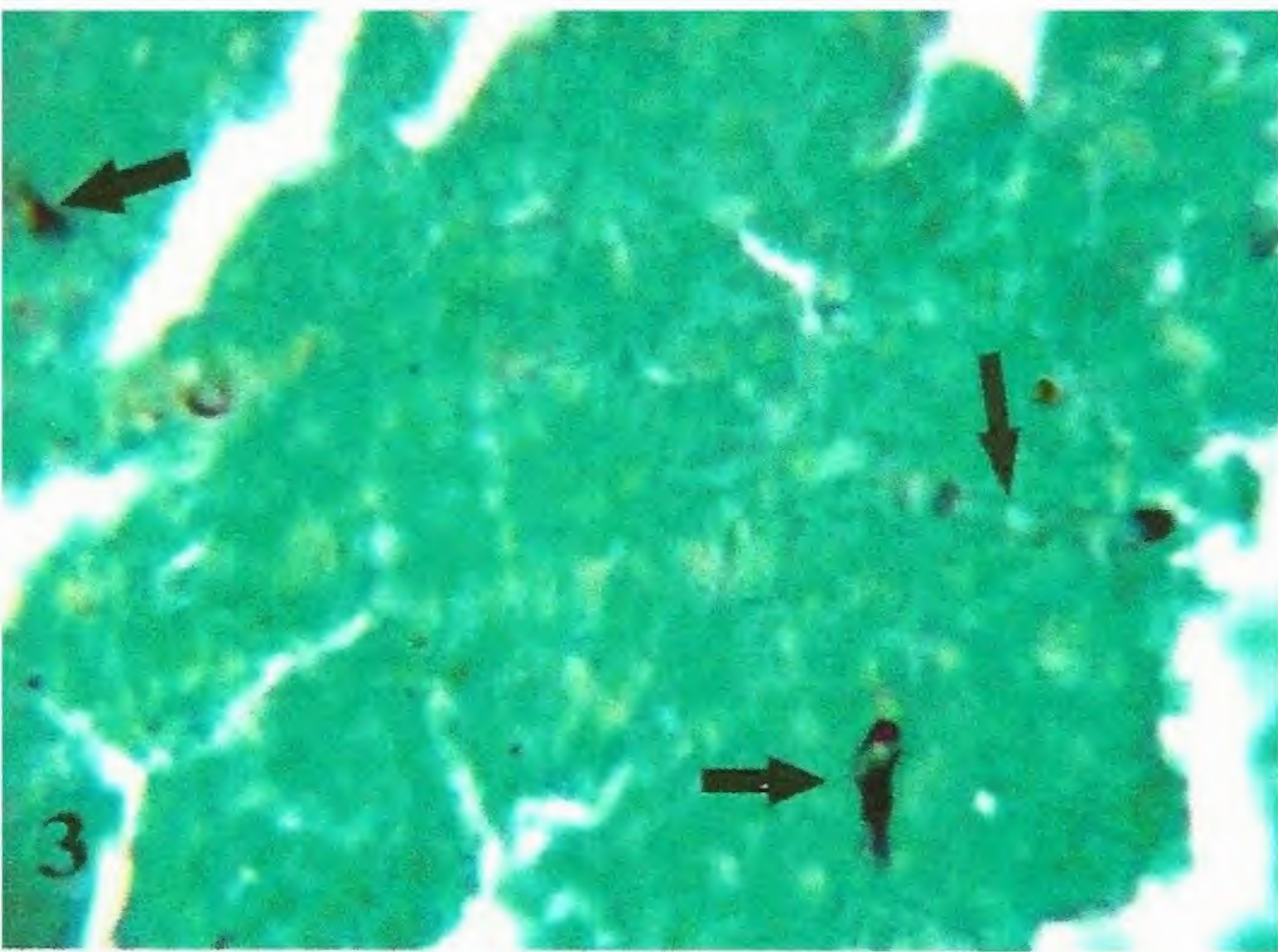

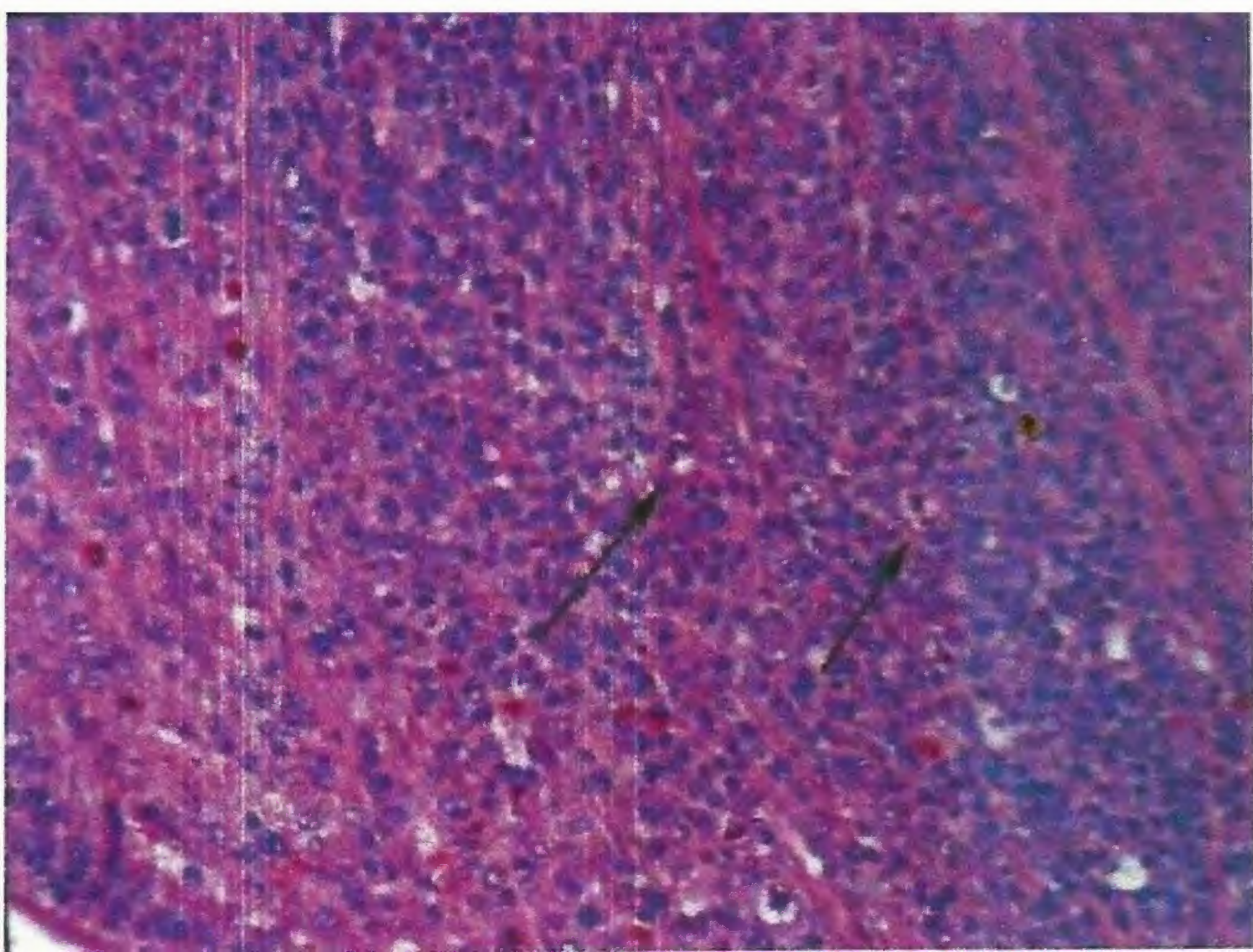

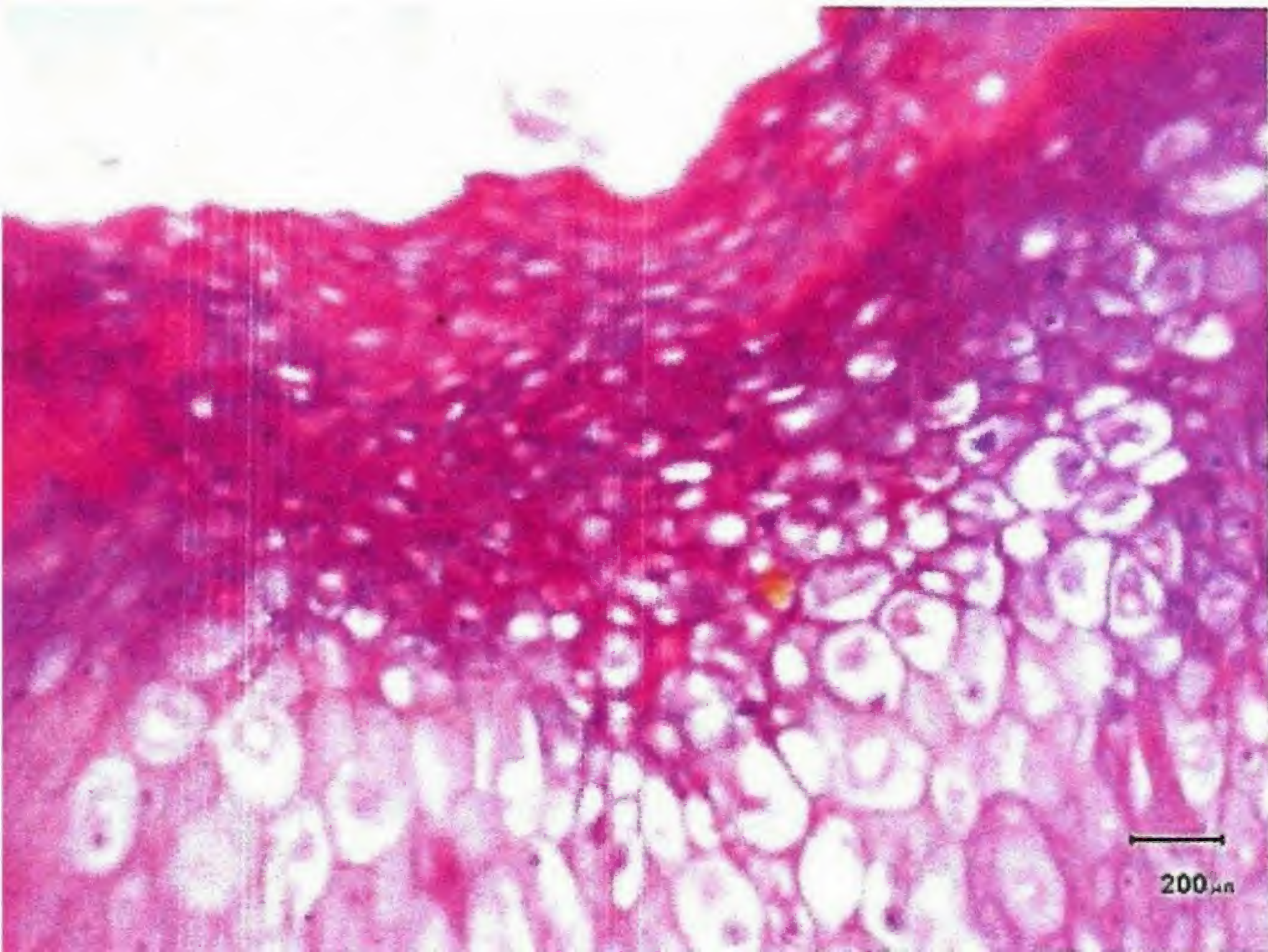

200 μm

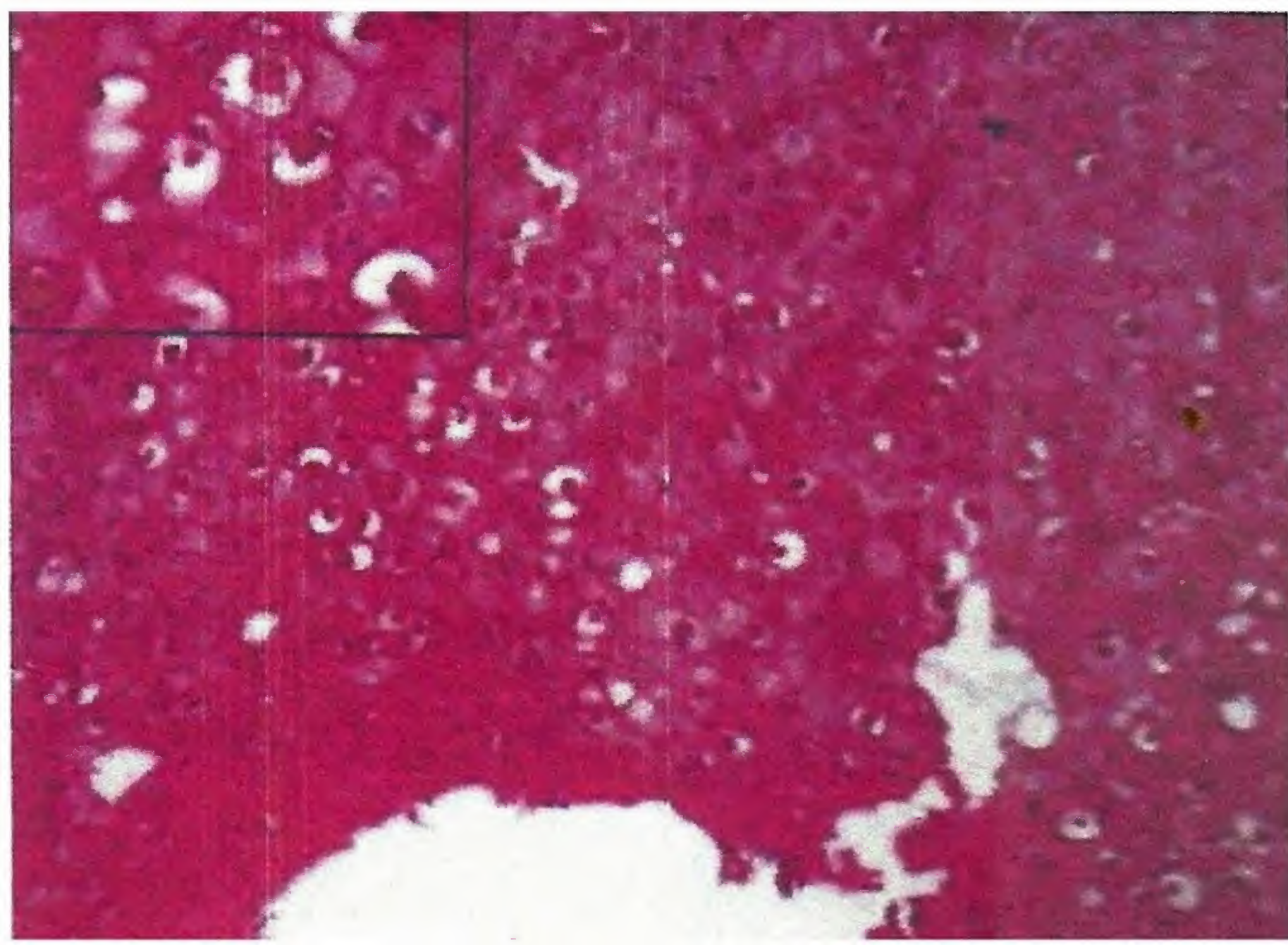

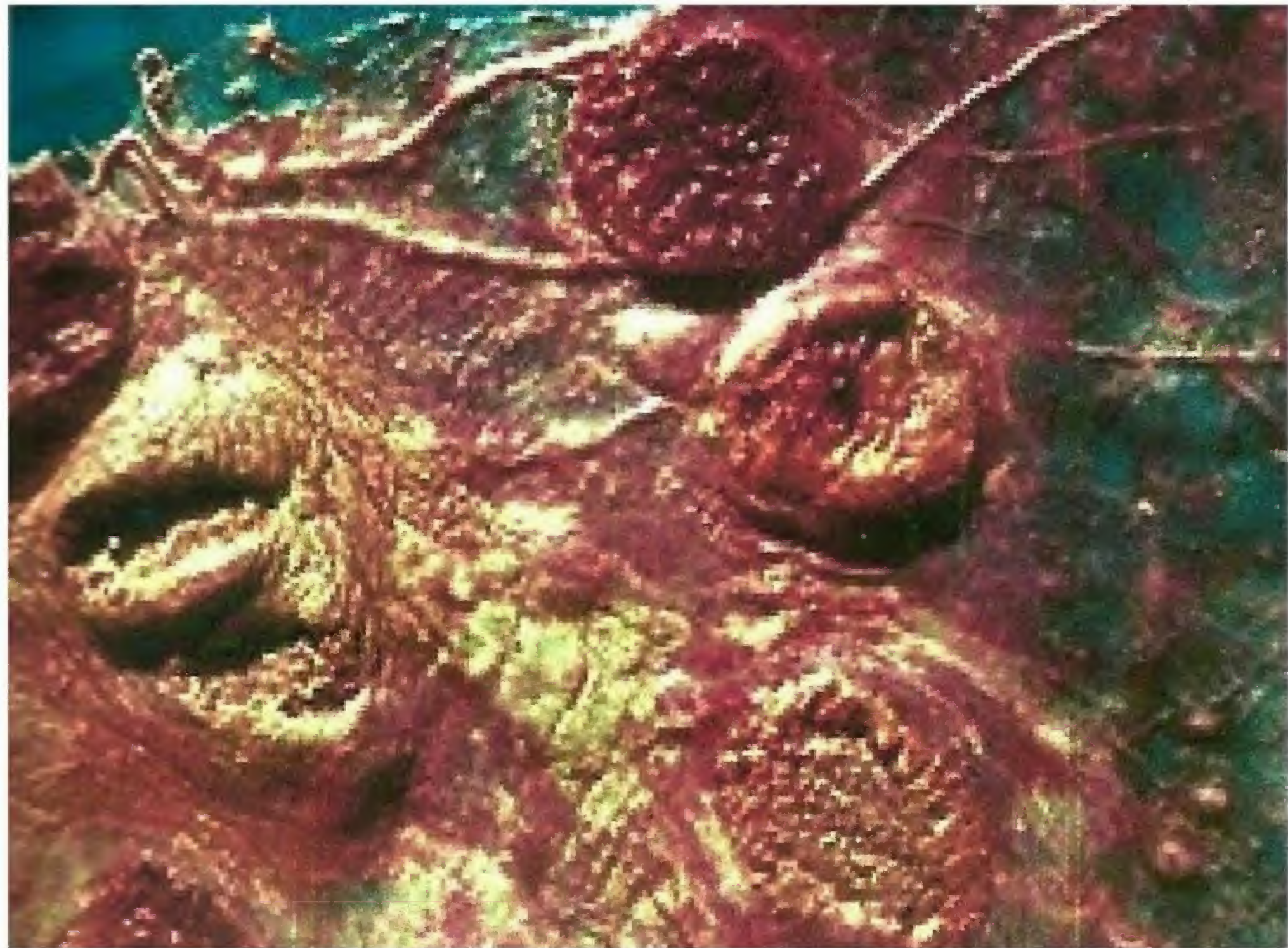

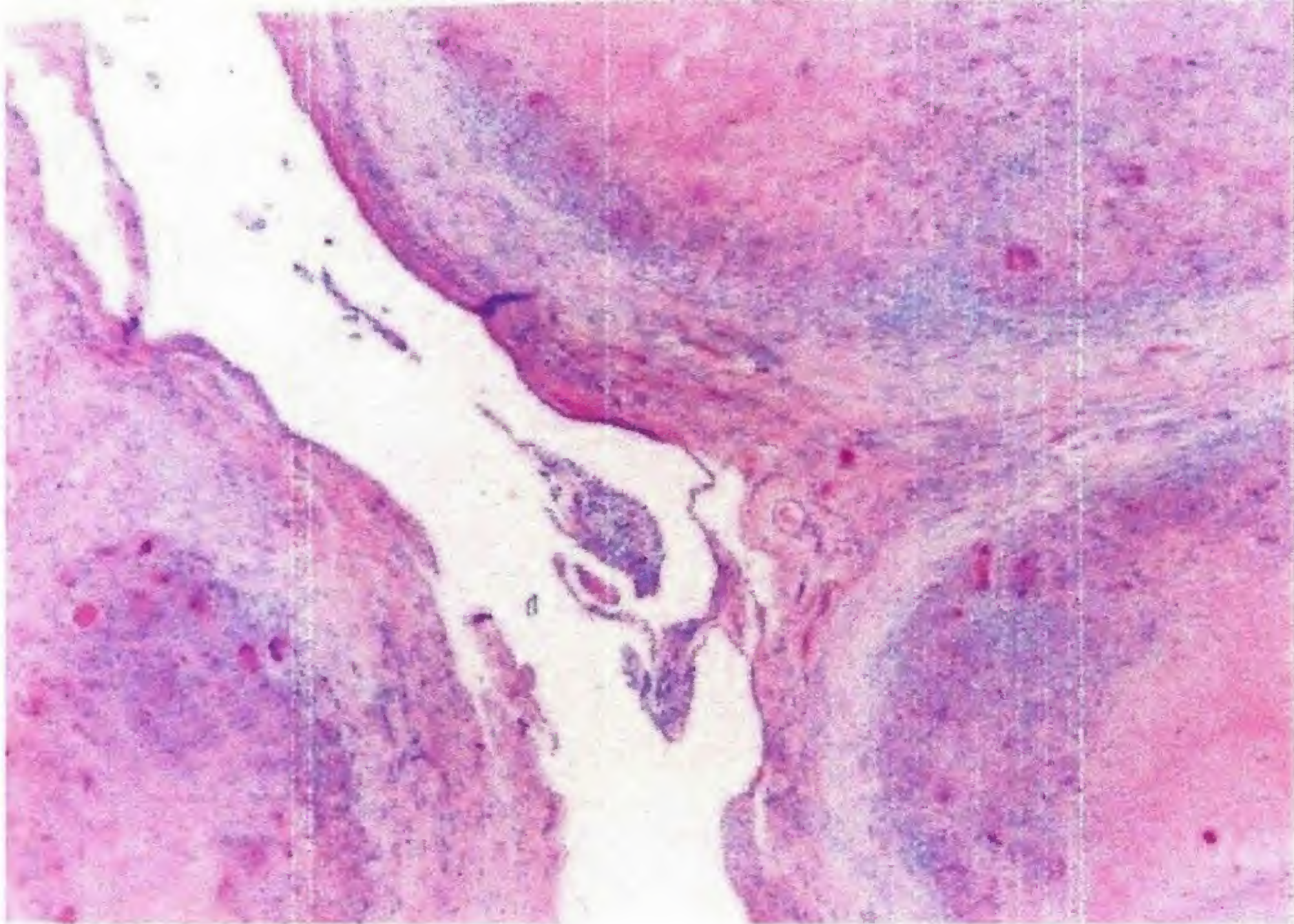

300 μm



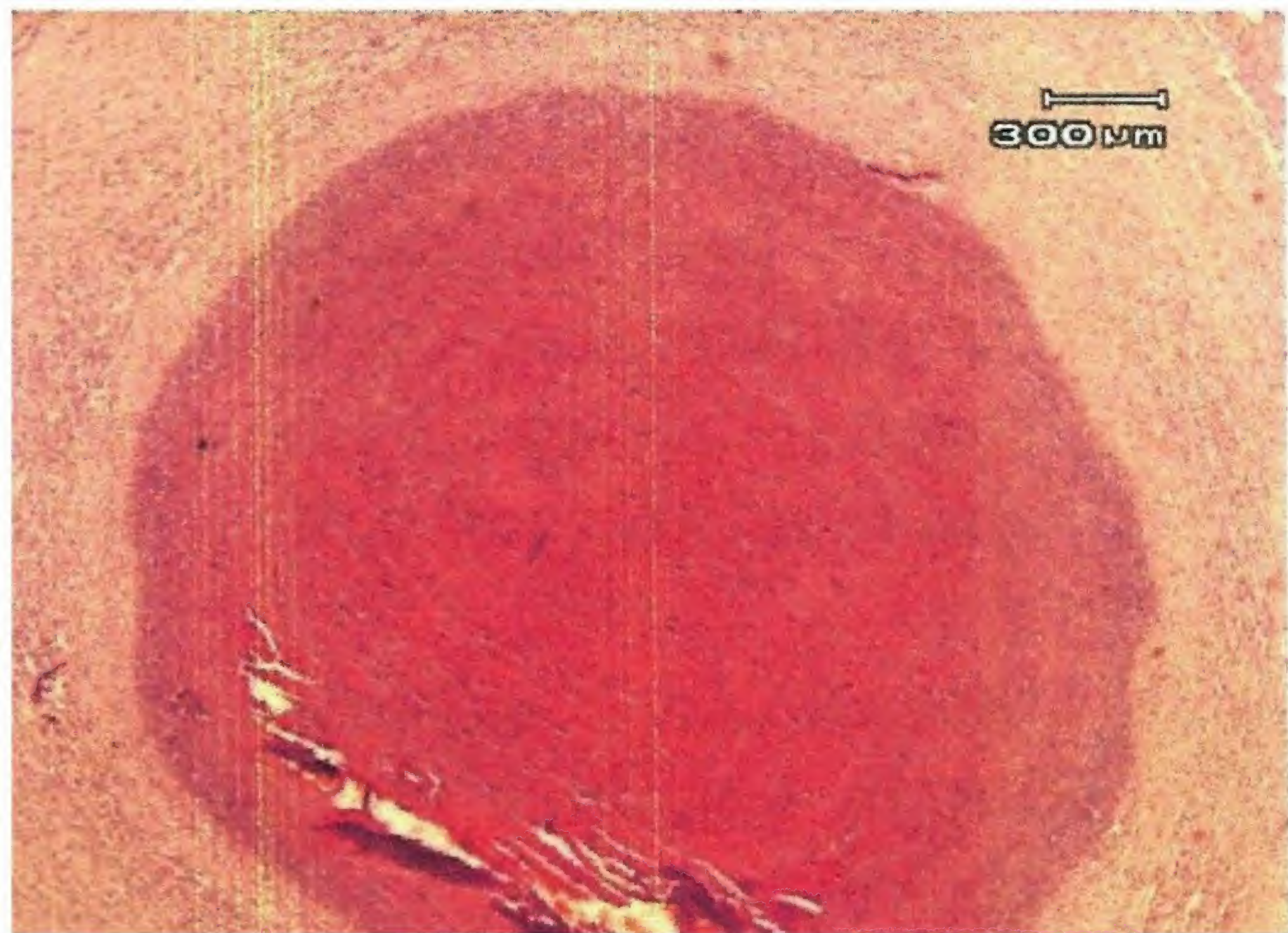

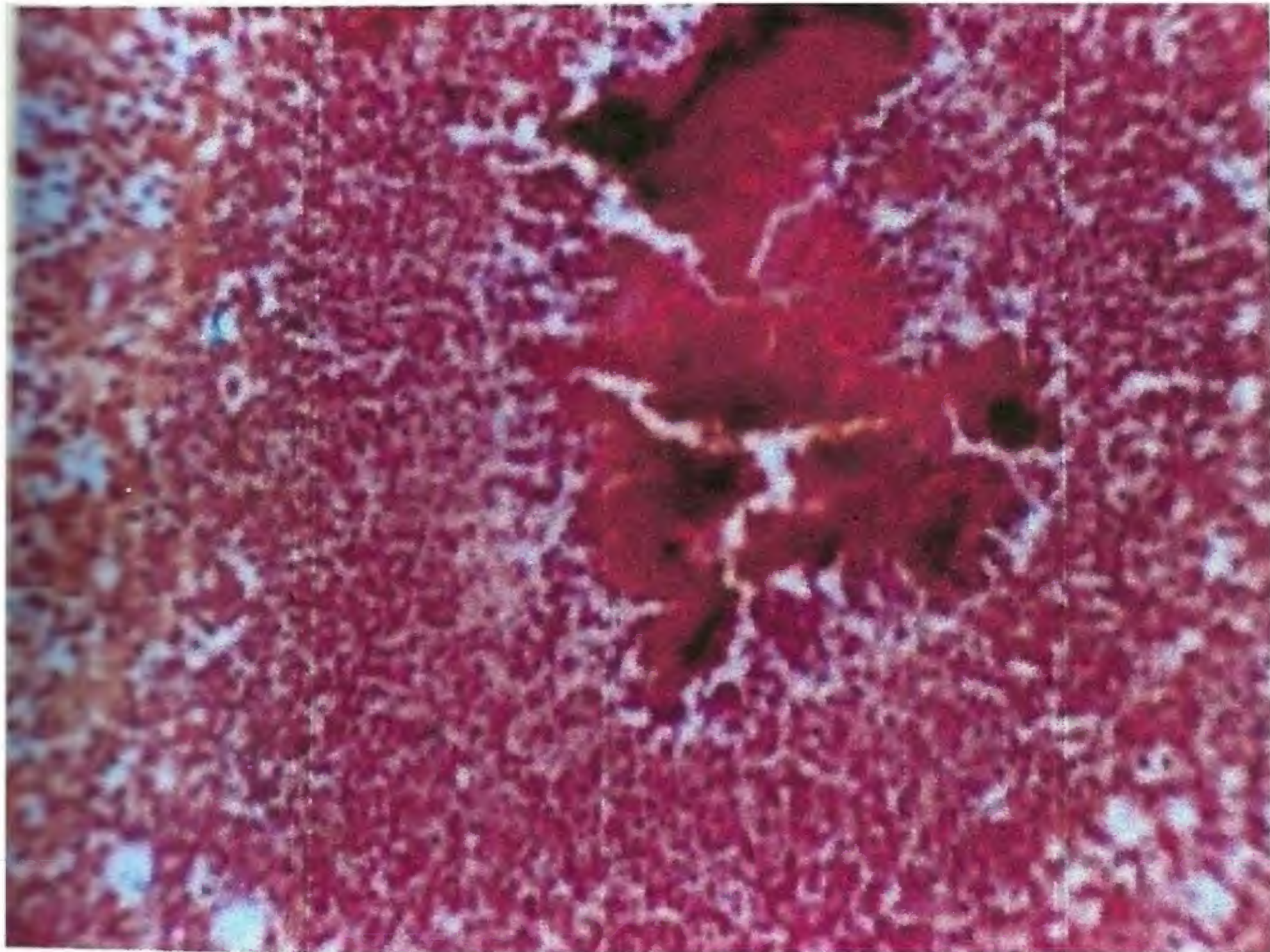

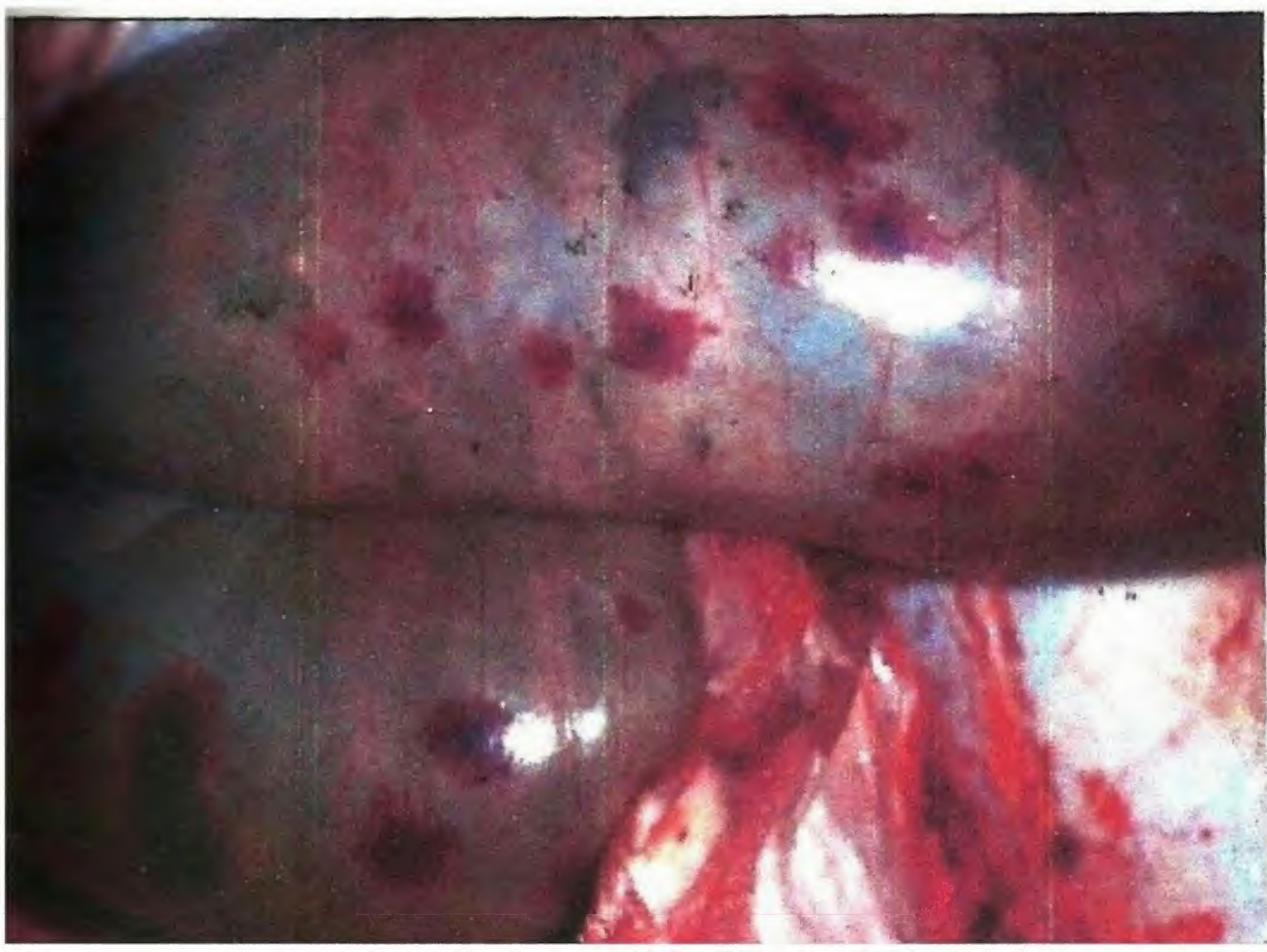

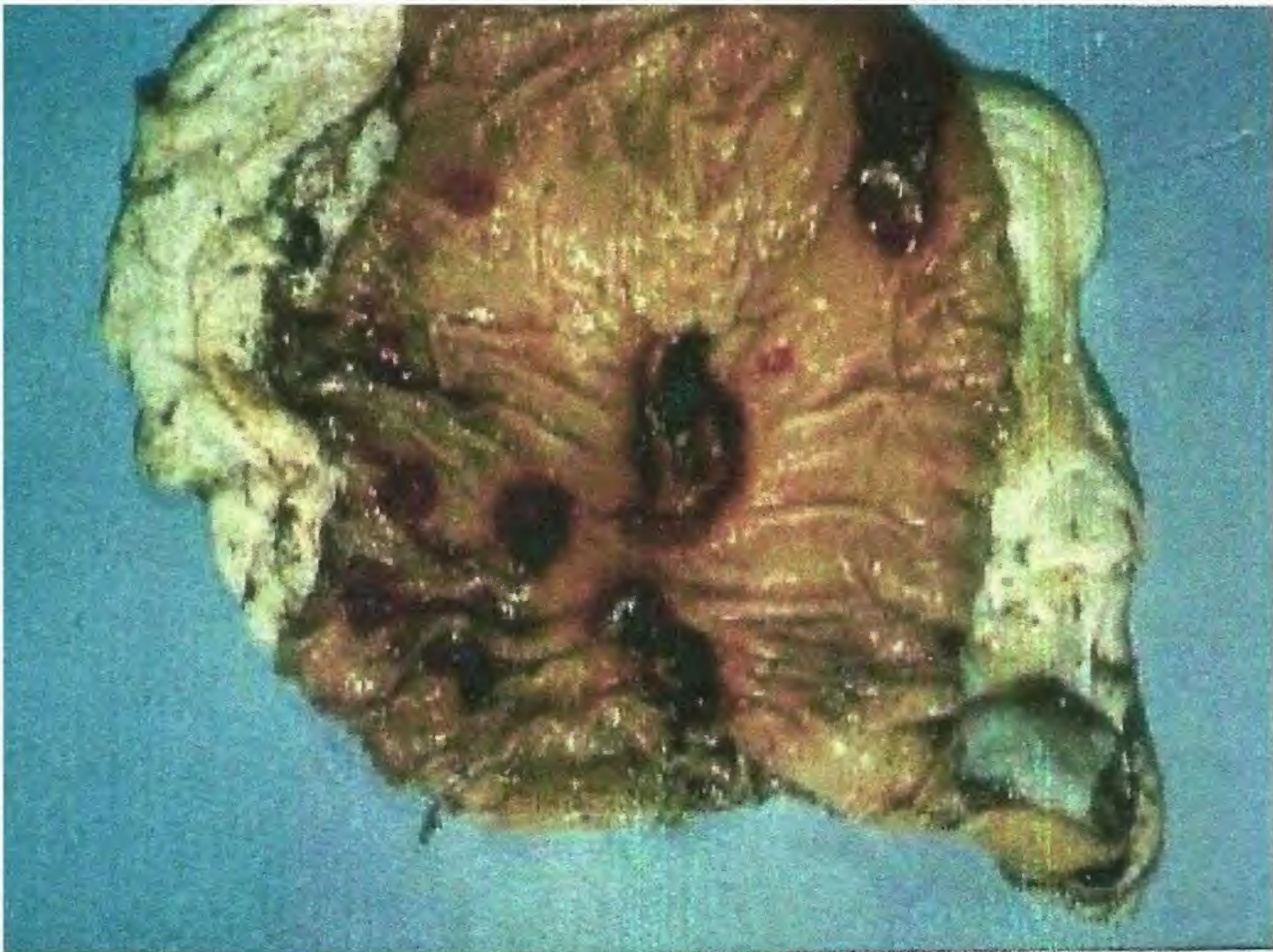

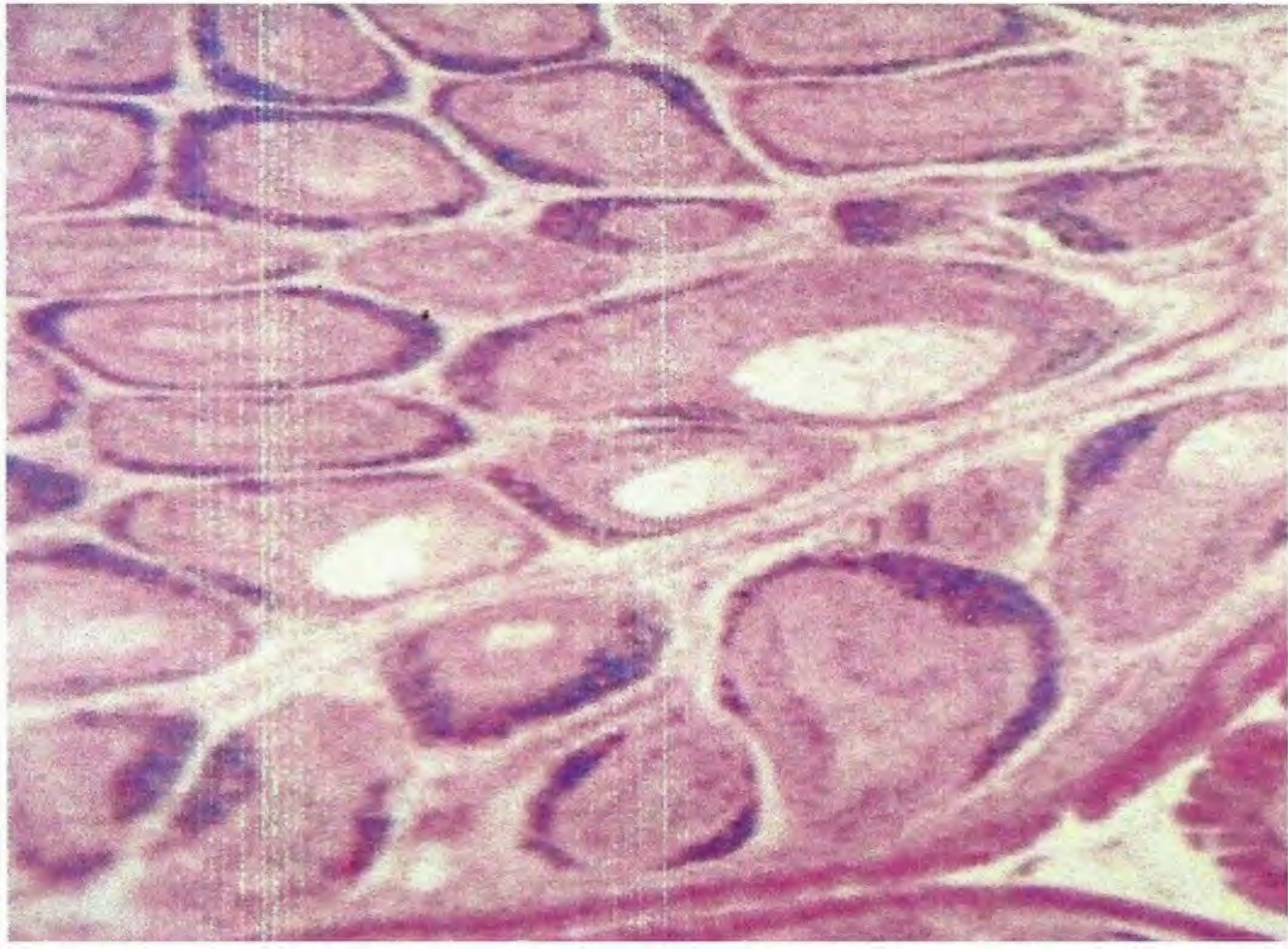

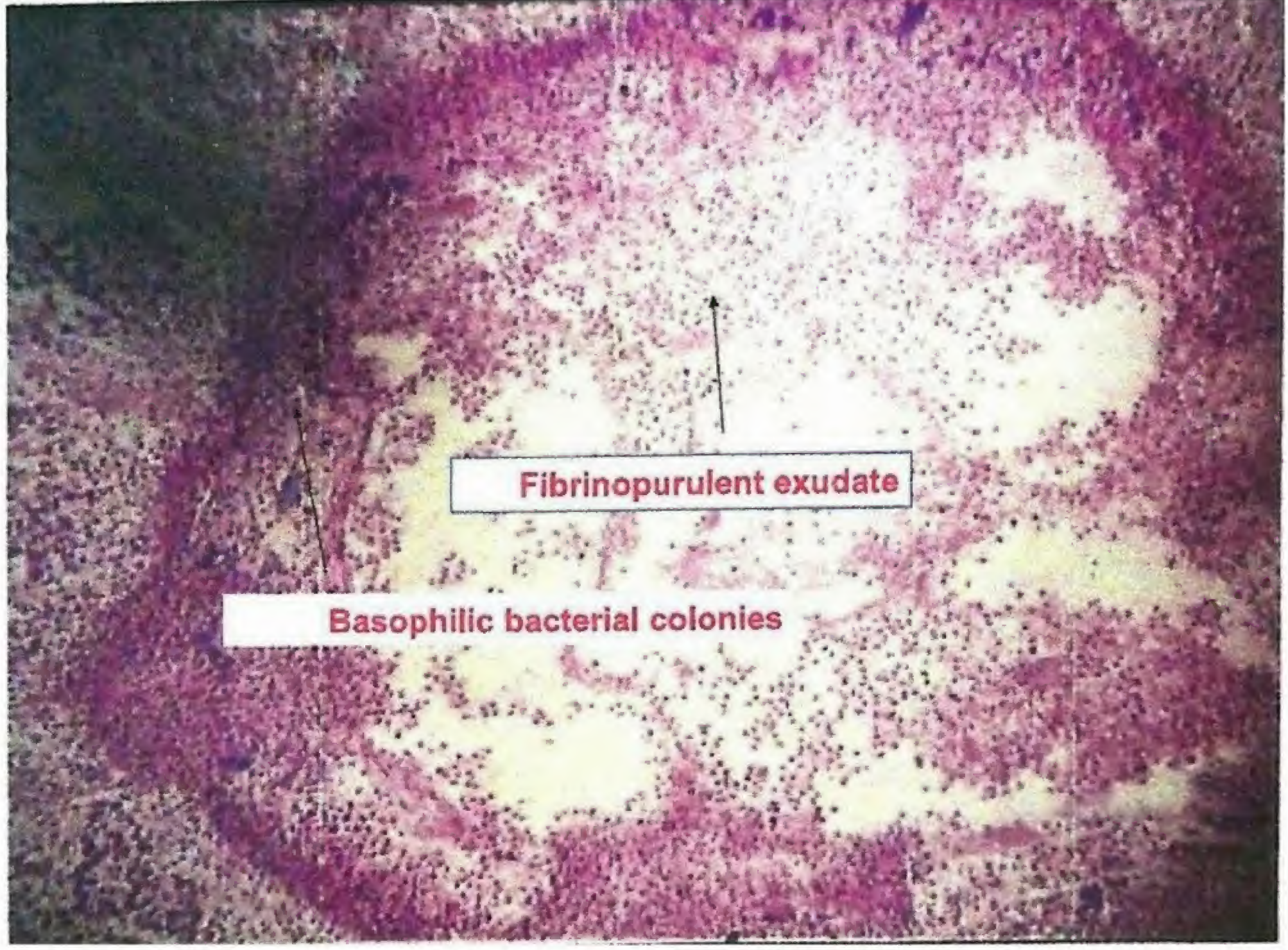

**Fibrinopurulent exudate**

**Basophilic bacterial colonies**

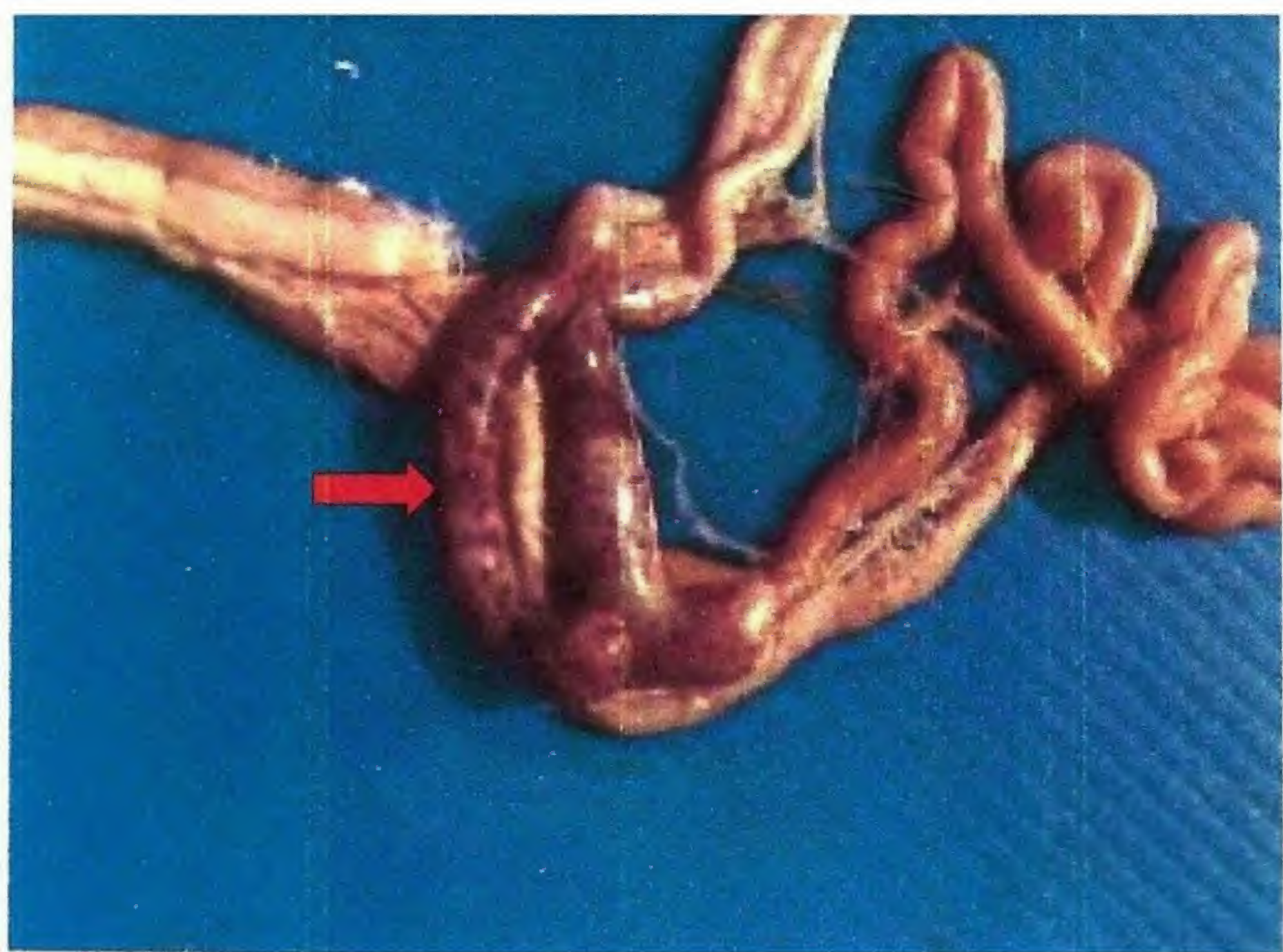

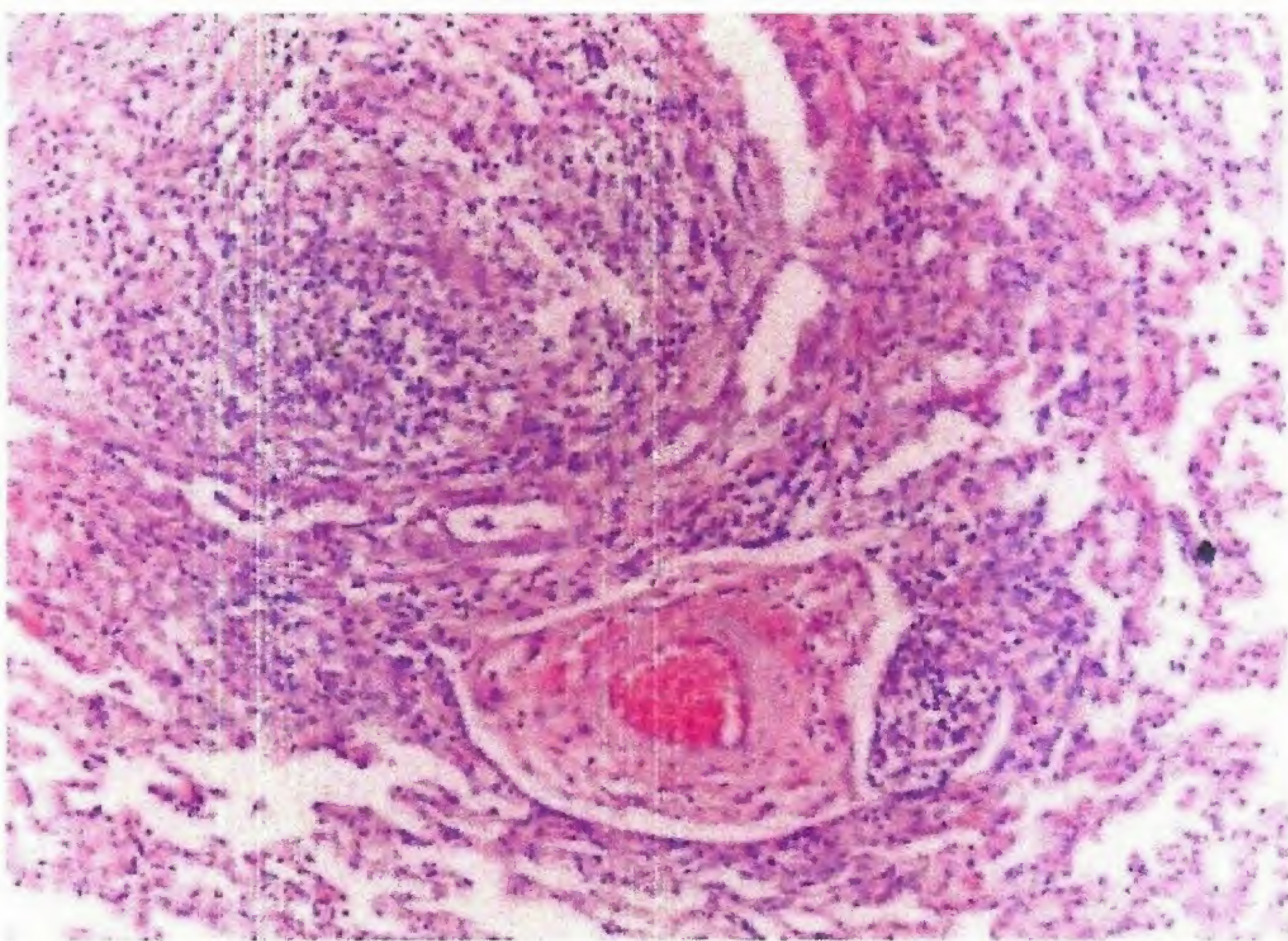

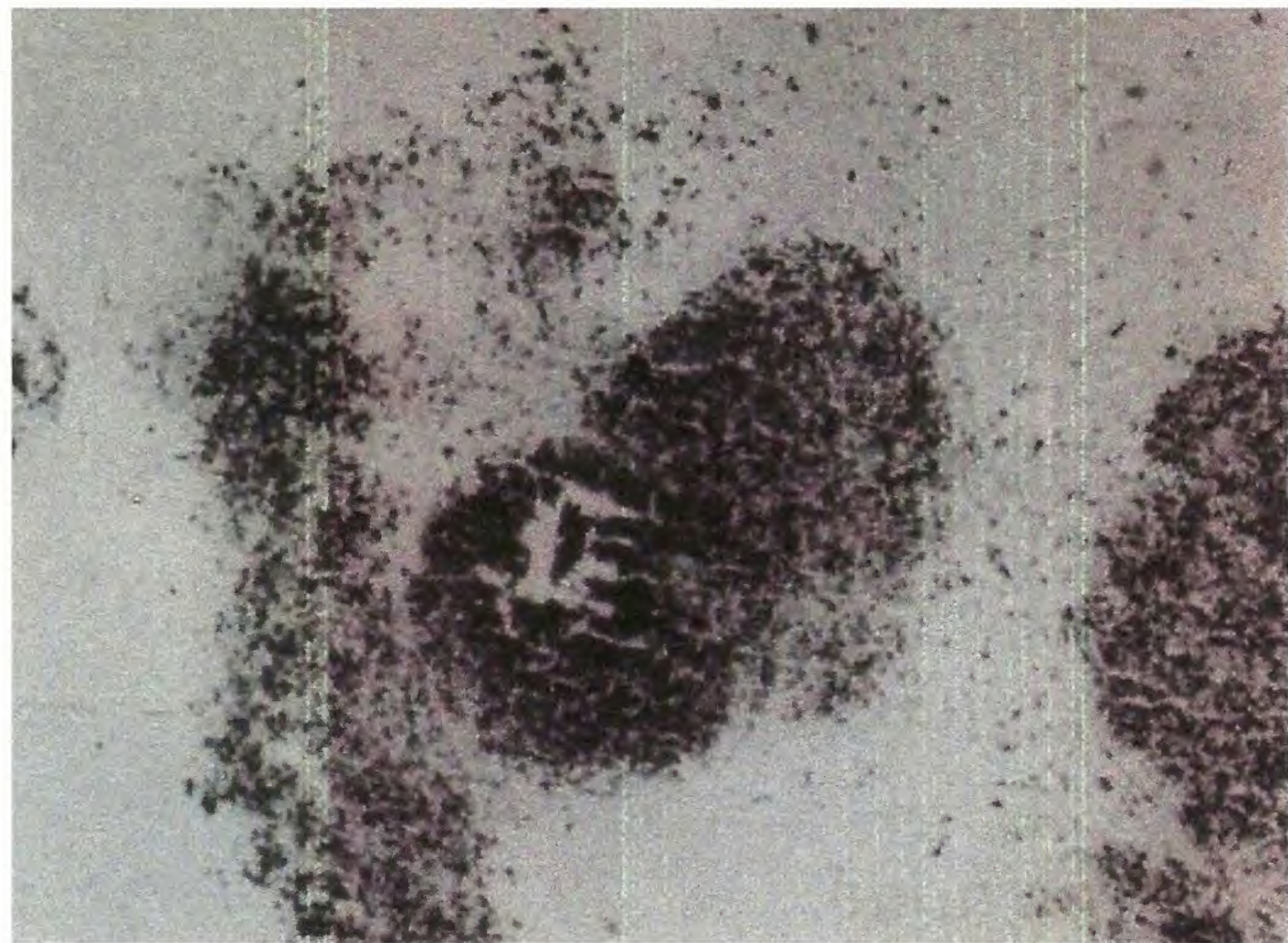

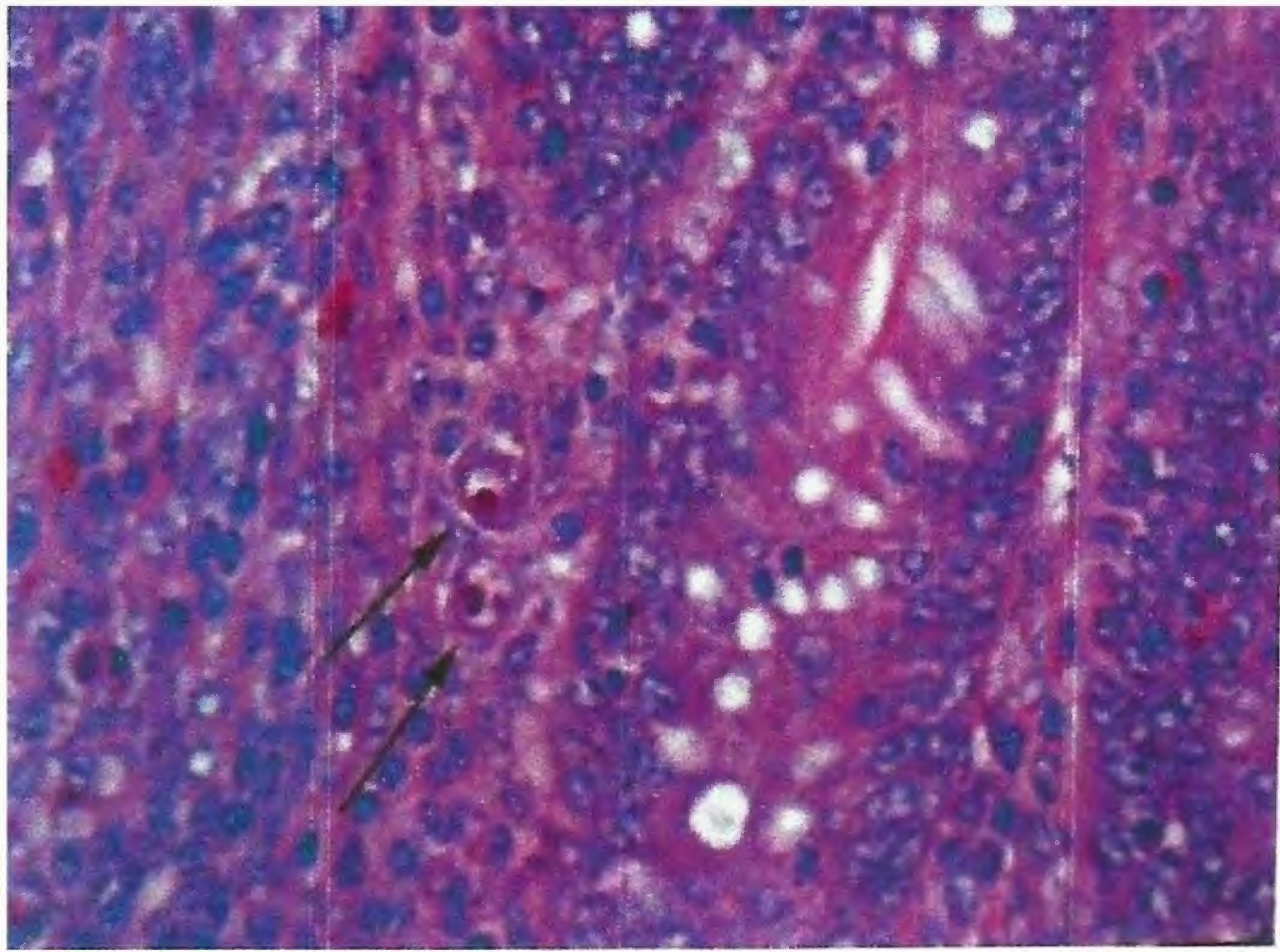

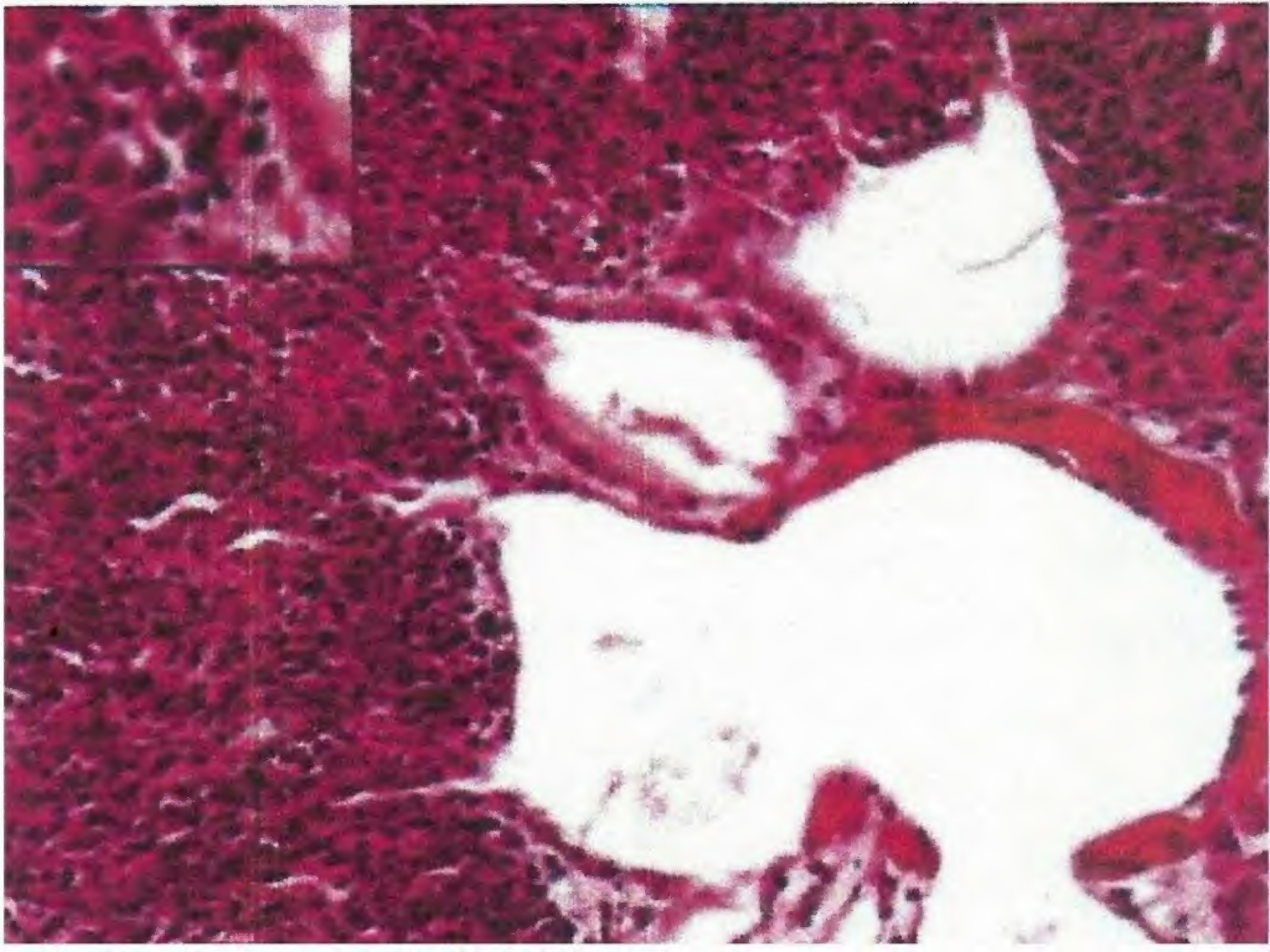

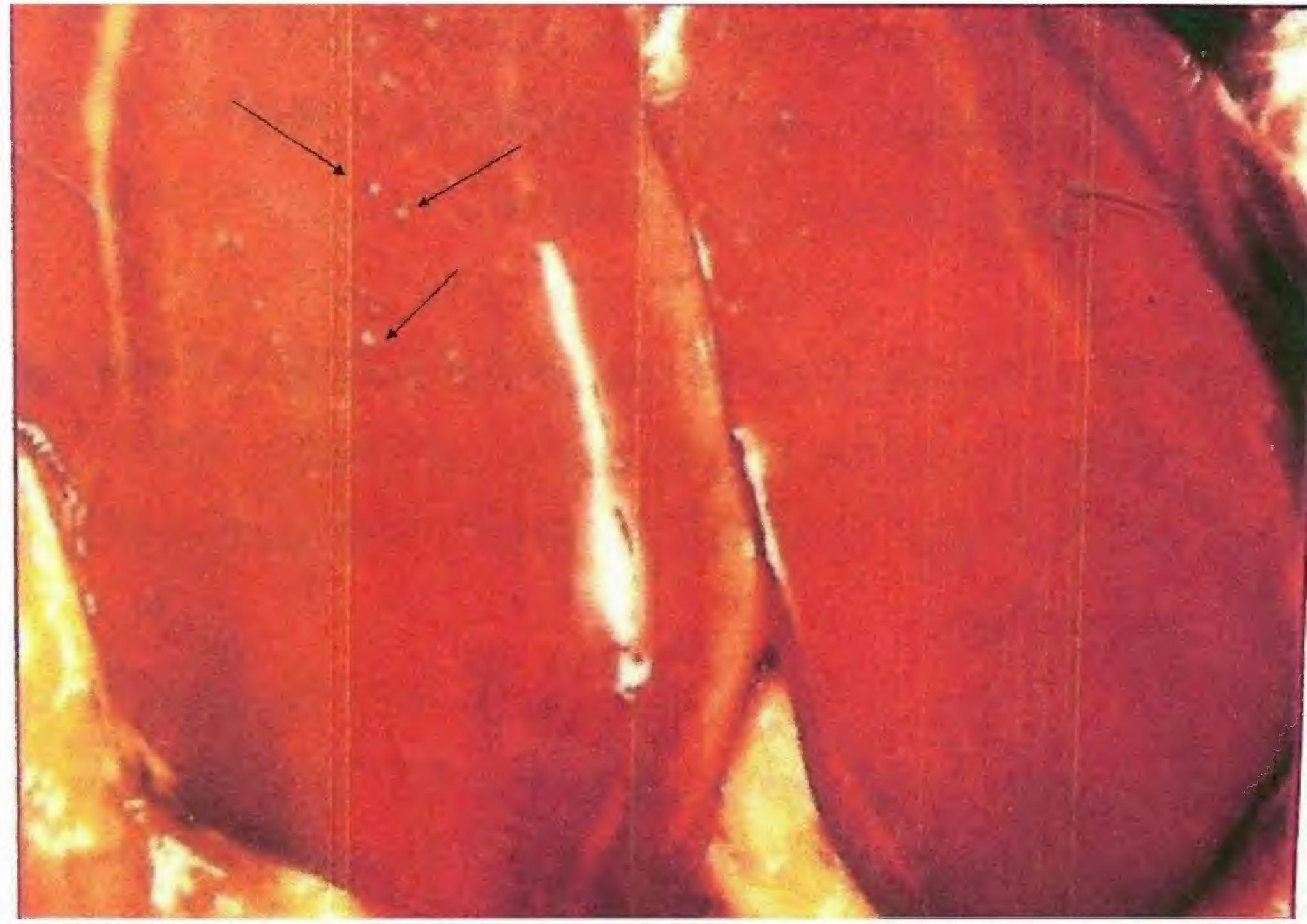

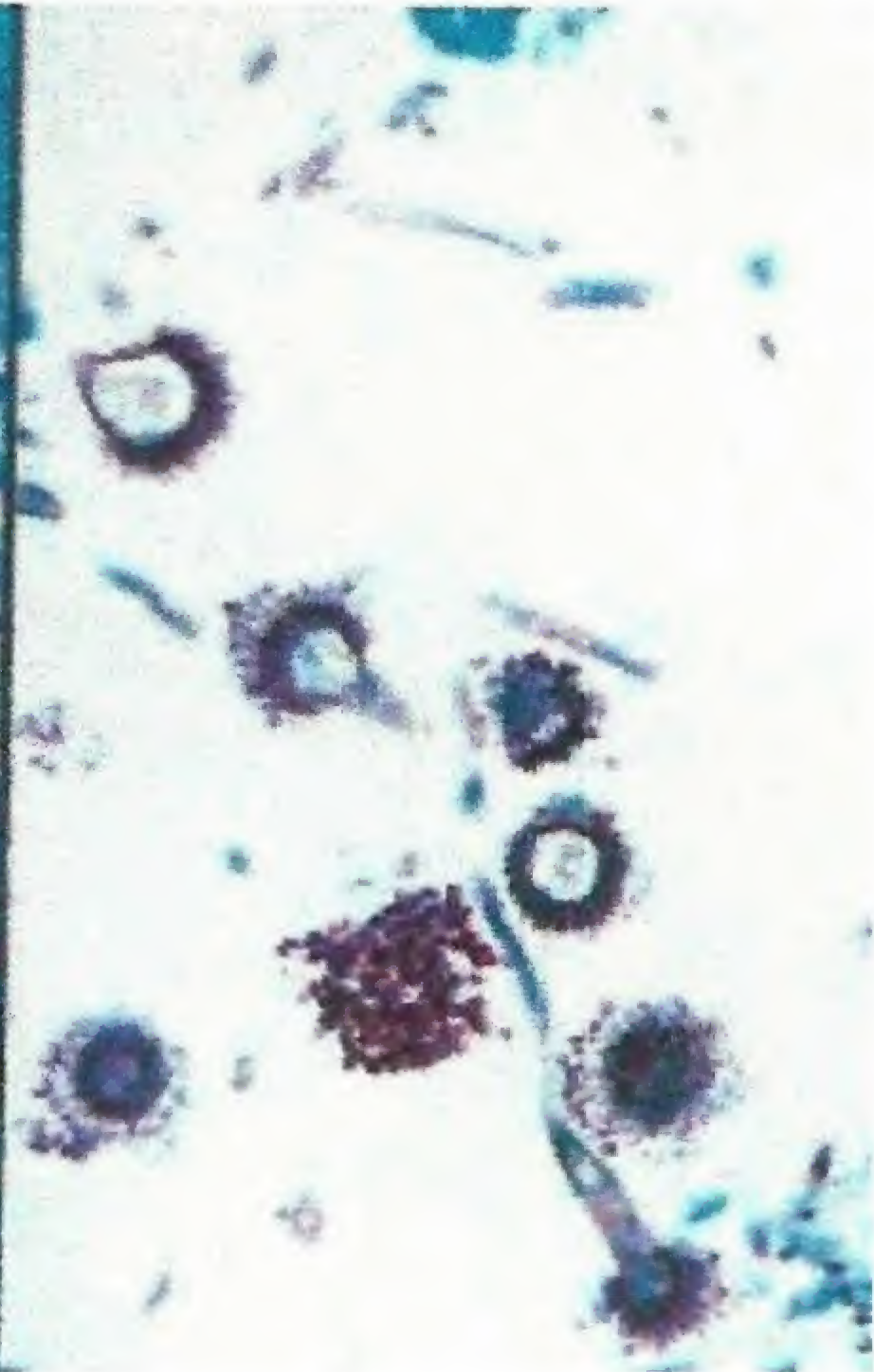

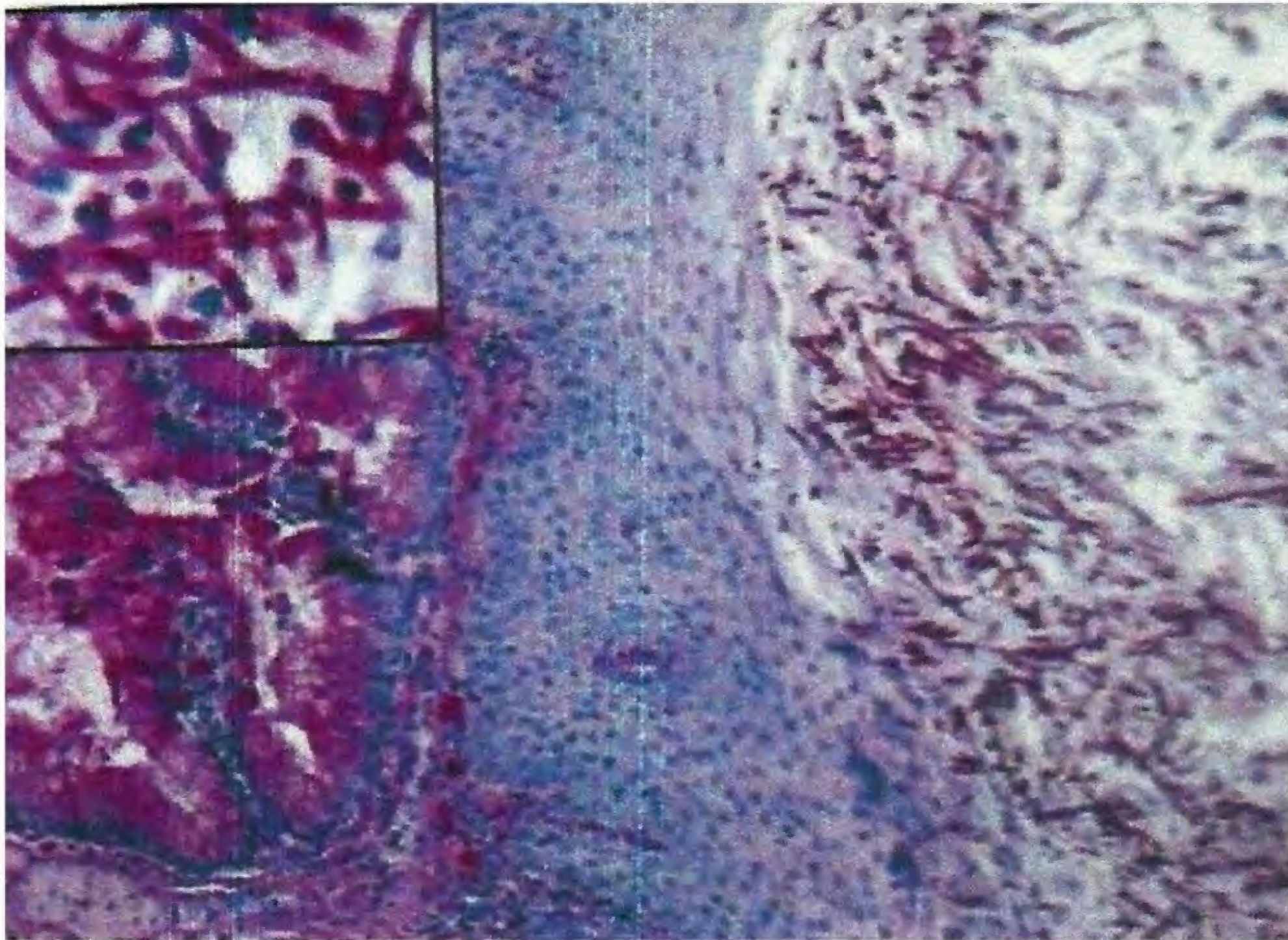

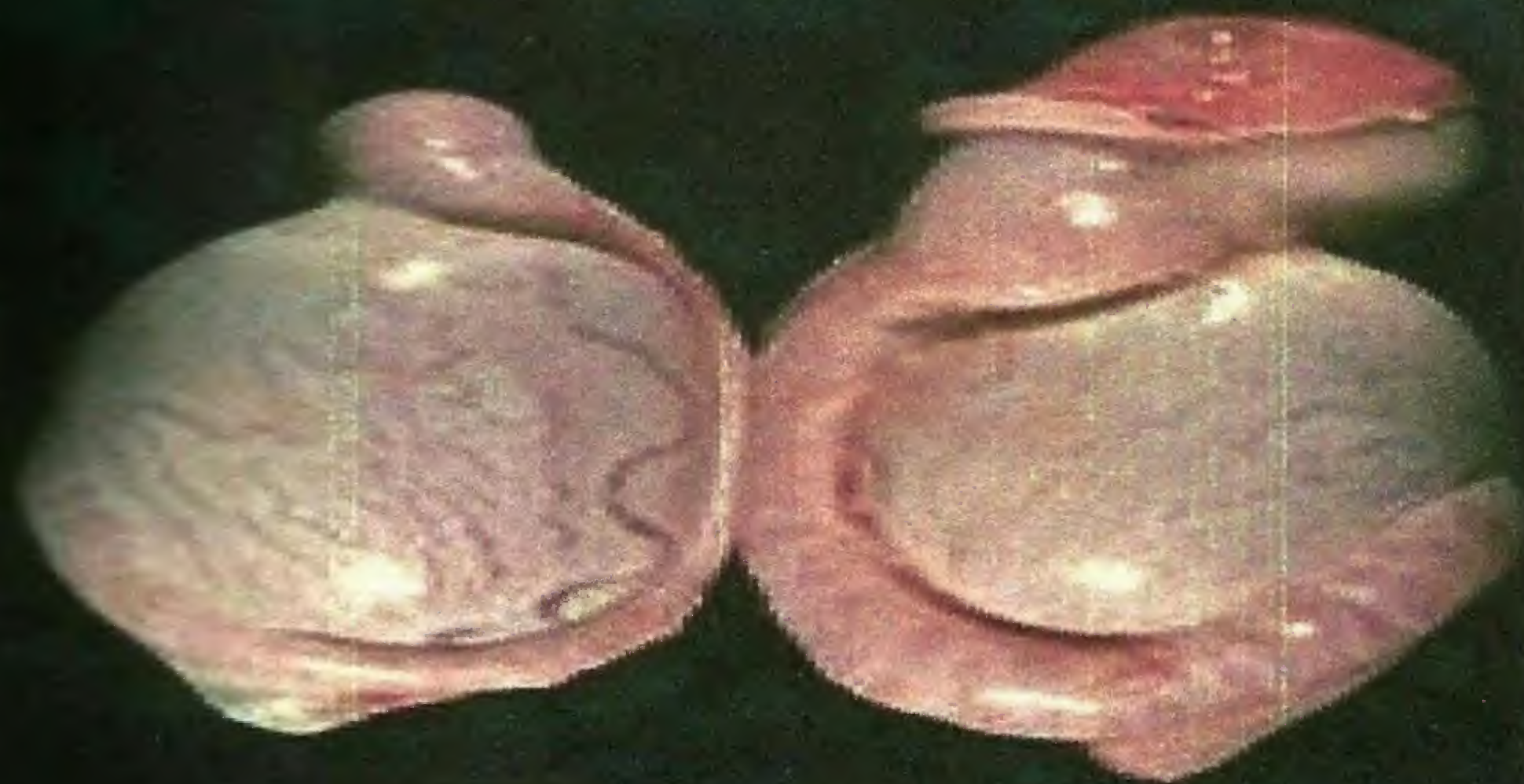

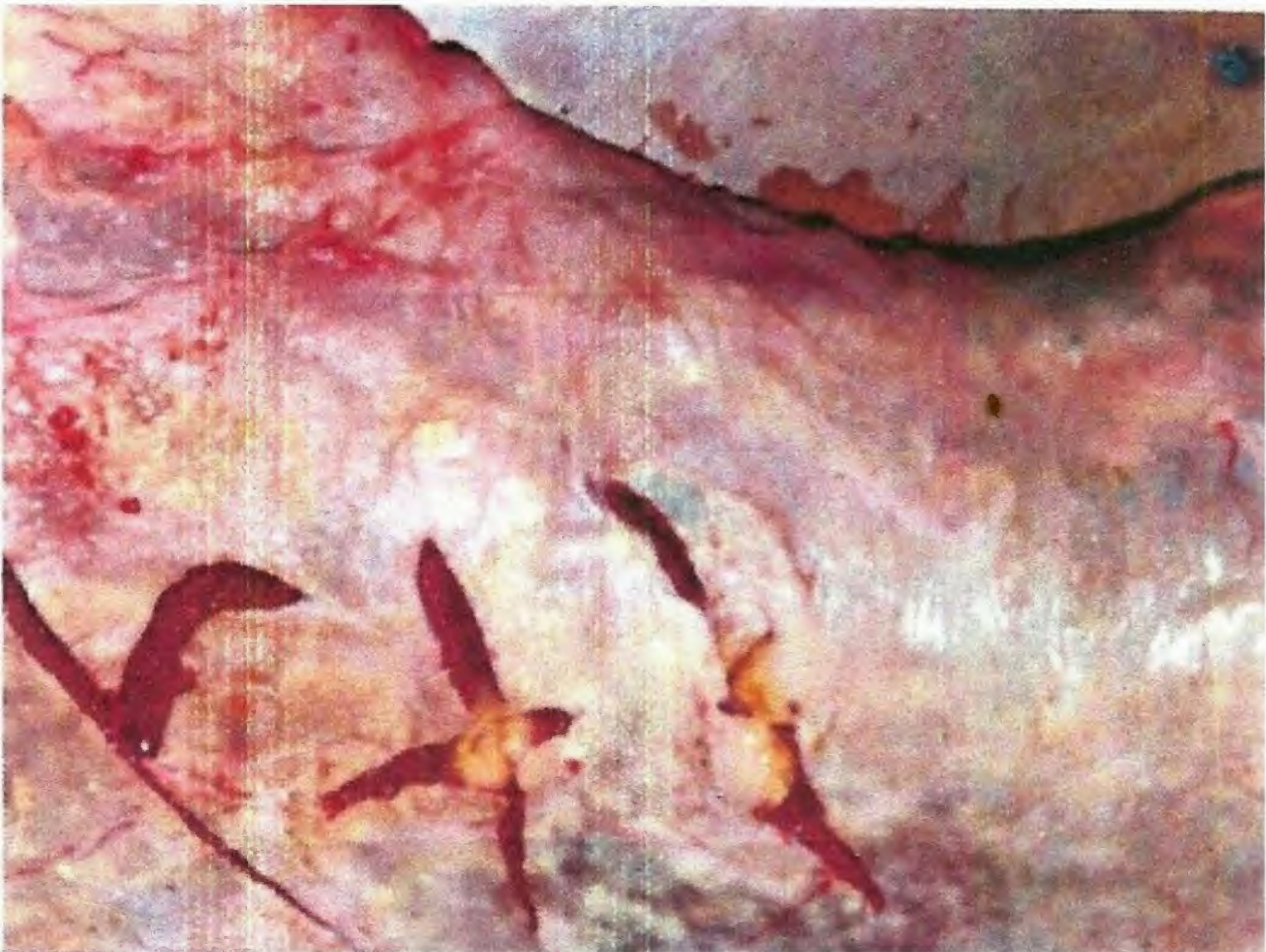

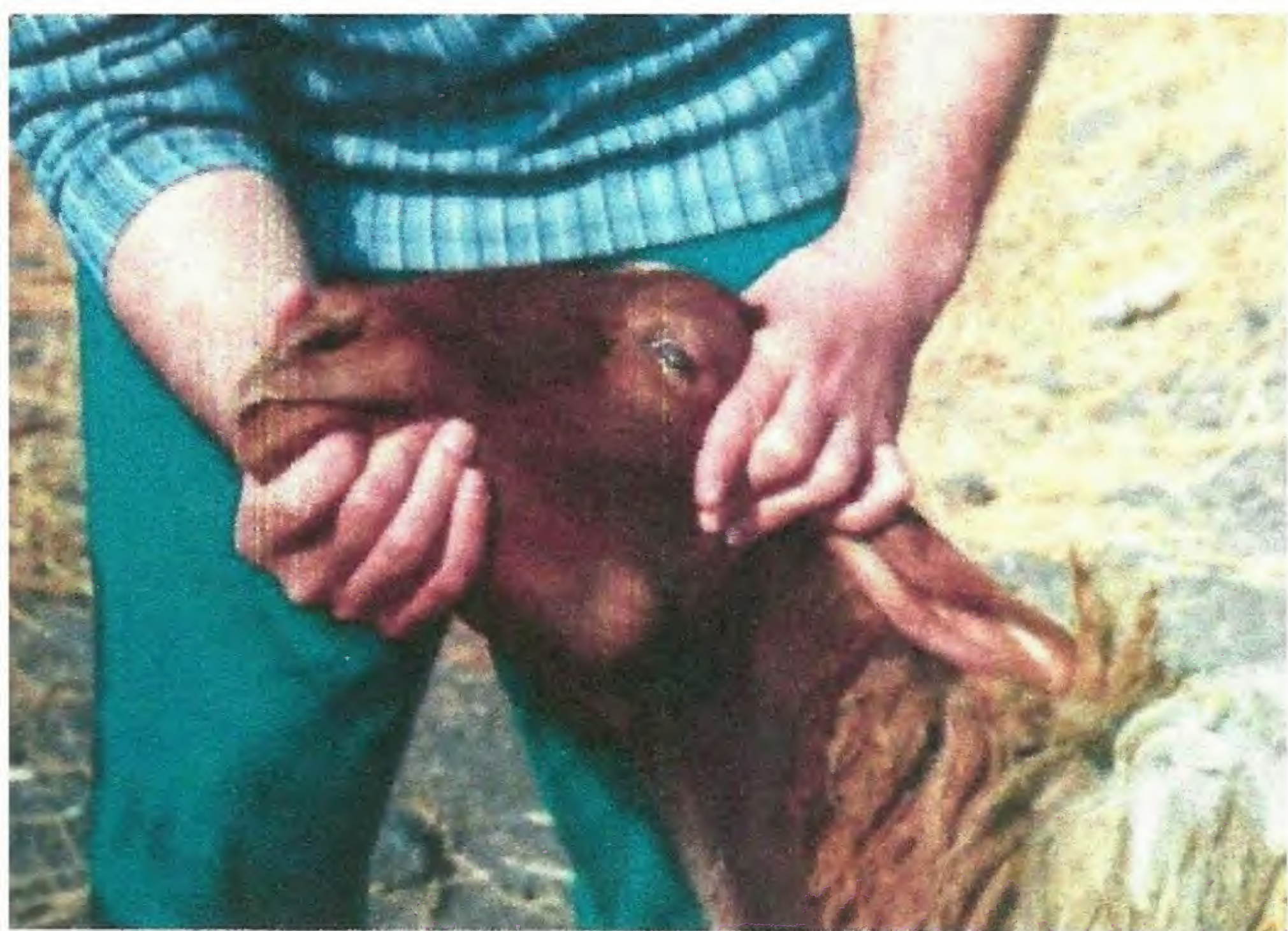

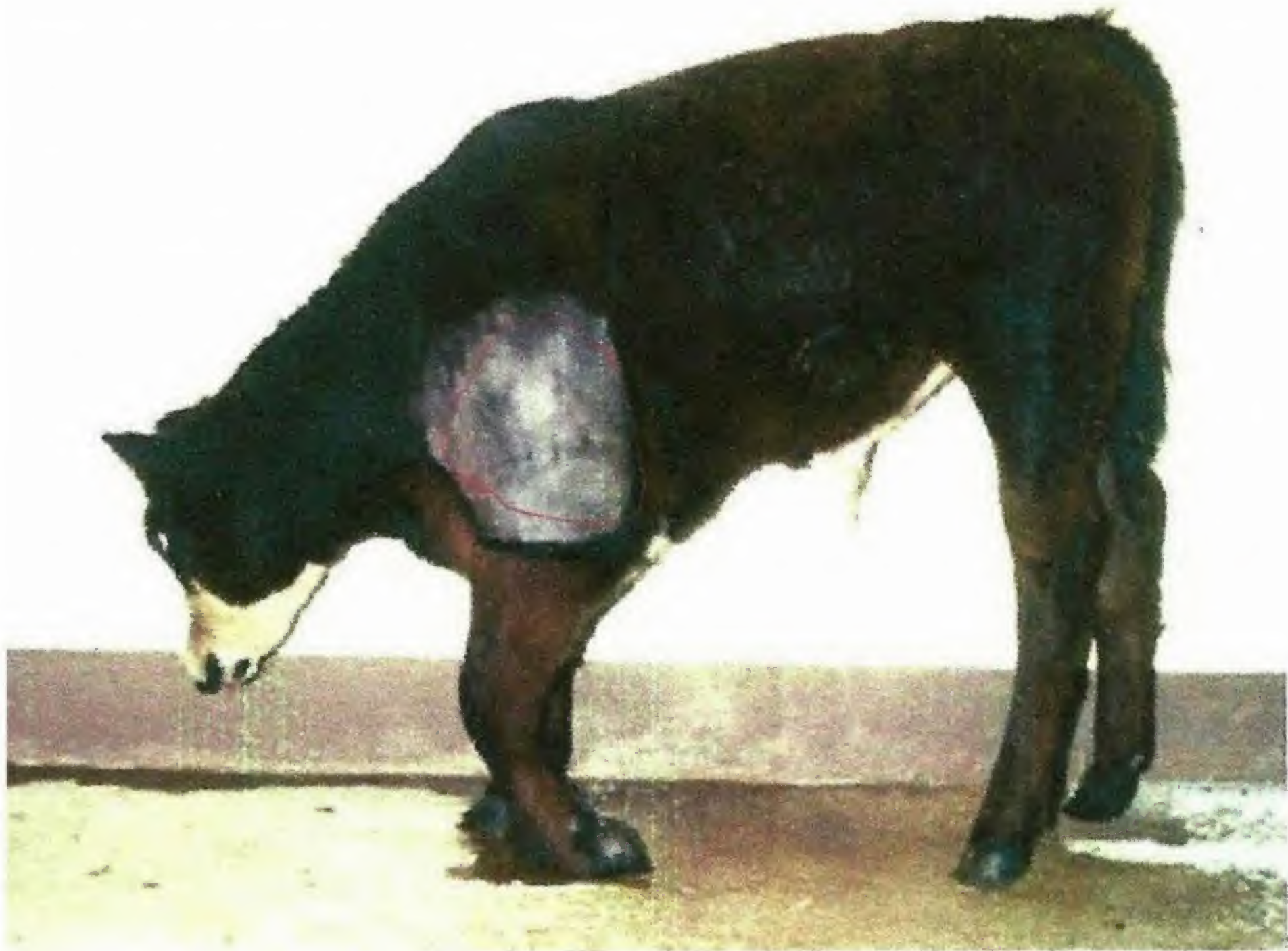

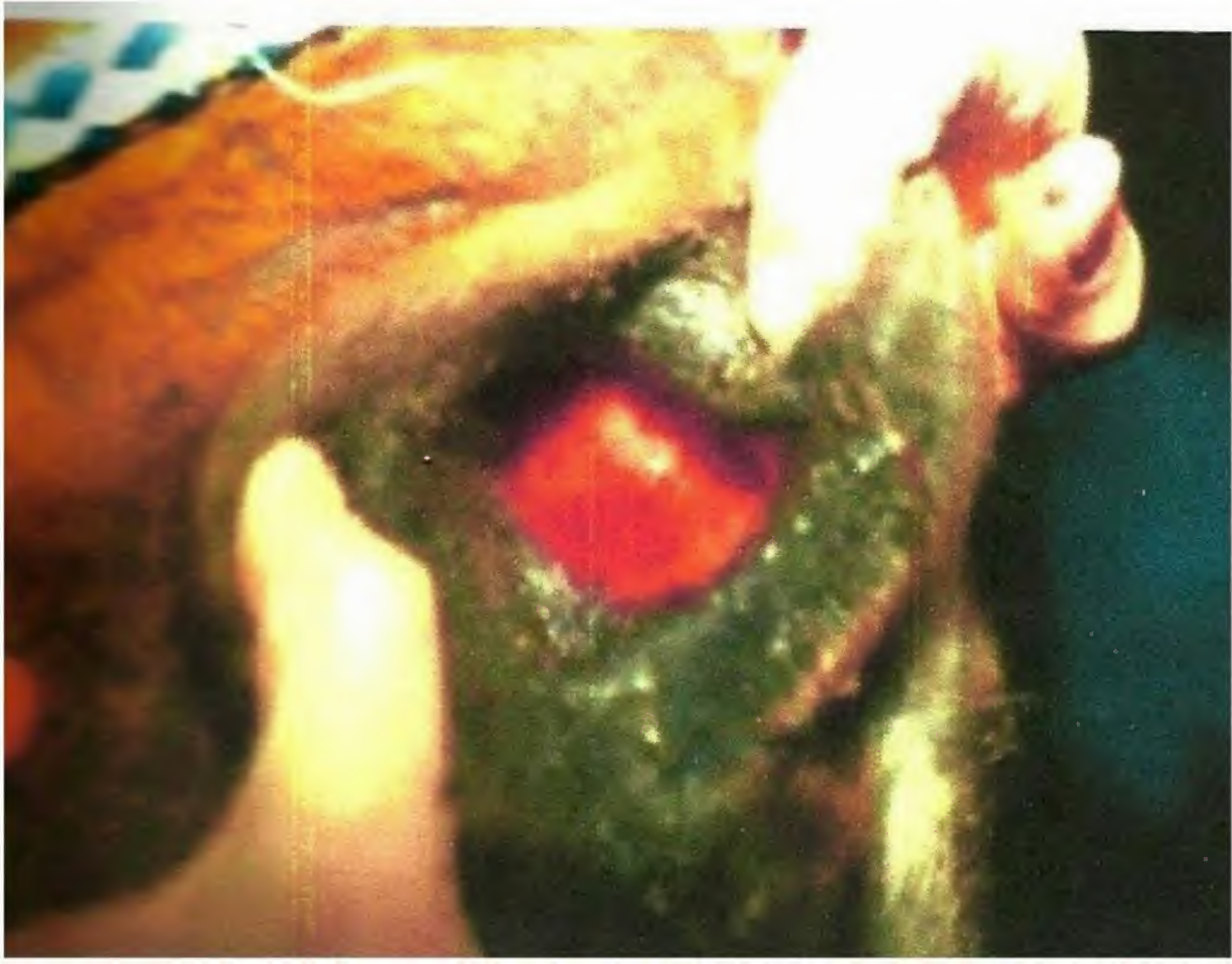

**Fibrinonecrotic material**



**Desquamated epithelium**



**Edema**

